

Scalpel



Toothed dissecting Forceps

M. El Gindy



Teeth of toothed forceps

M. El Gindy



How to hold dissecting forceps

M. El Gindy



Non toothed dissecting Forceps

M. El Gindy



Fenestrated non toothed Forceps

M. El Gindy

Artery Forceps
(Haemostatic)



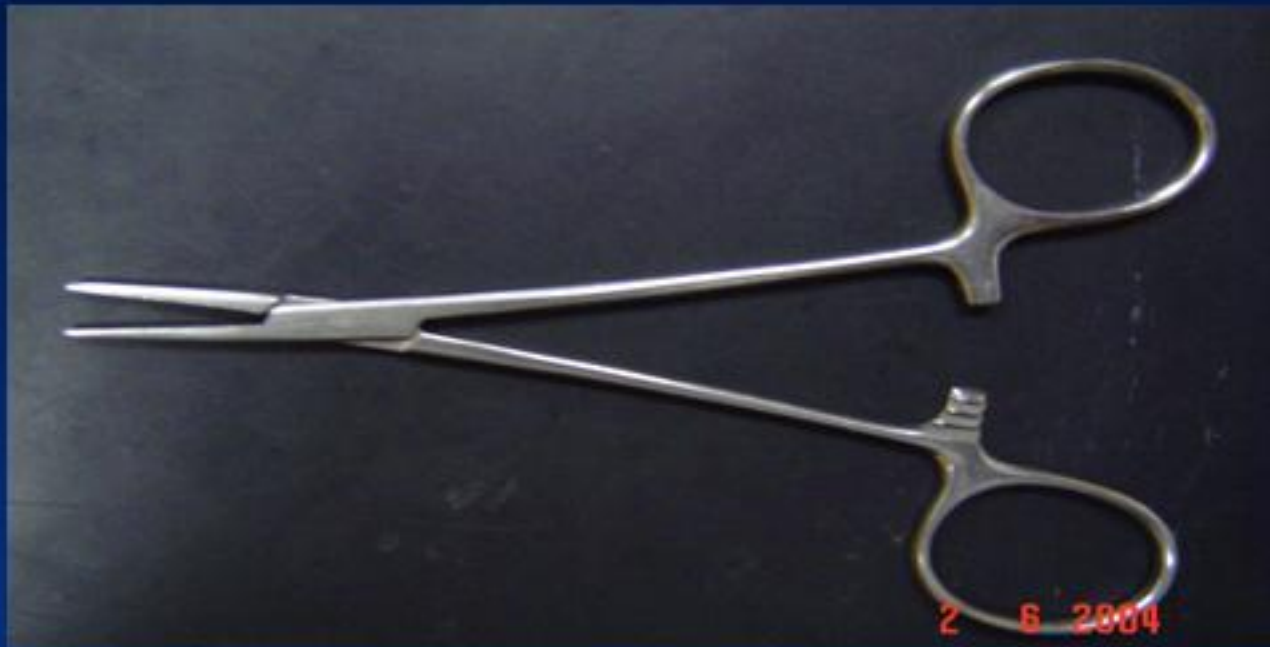

Mosquito Forceps

M. El Gindy



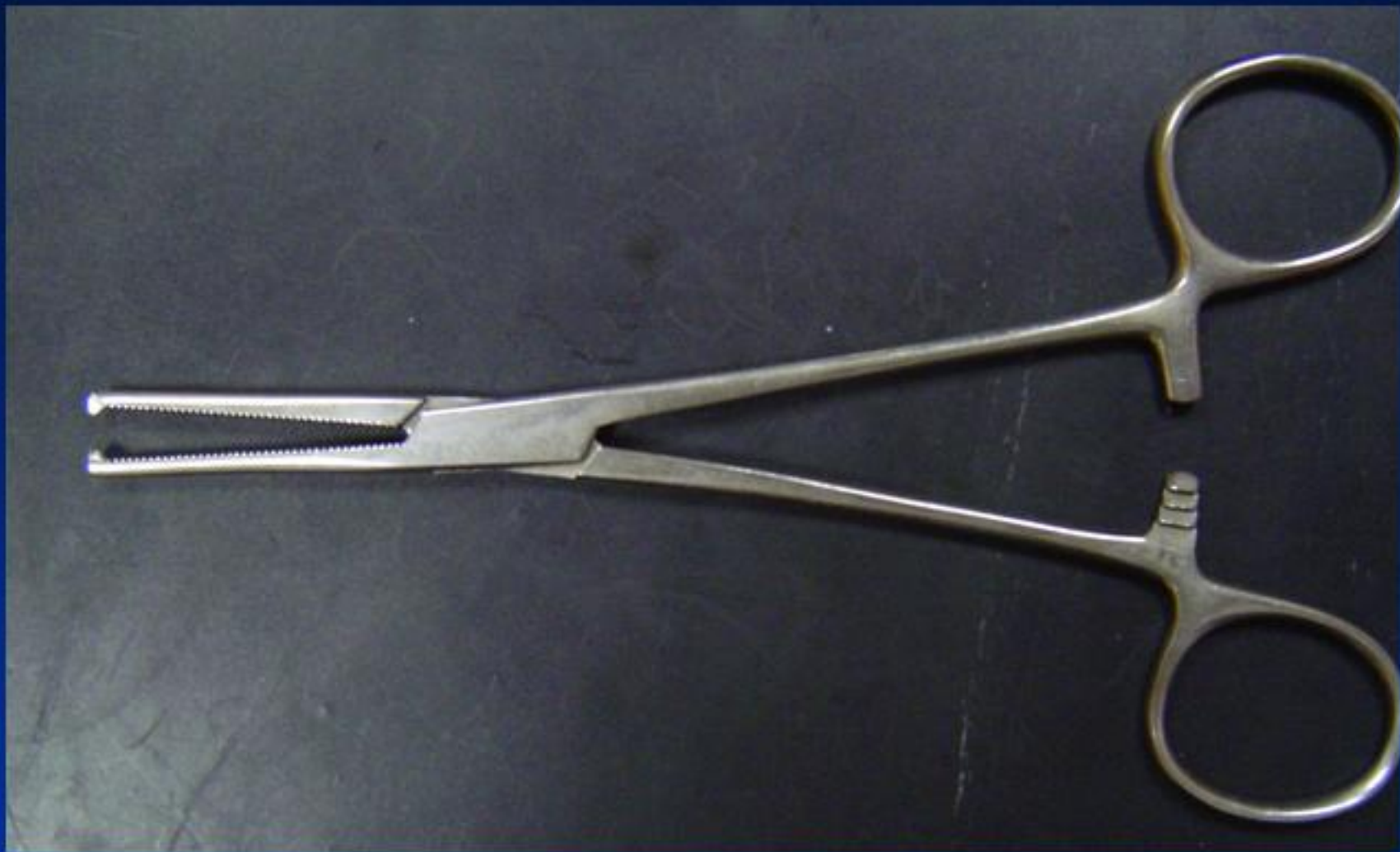

Kocher's Forceps



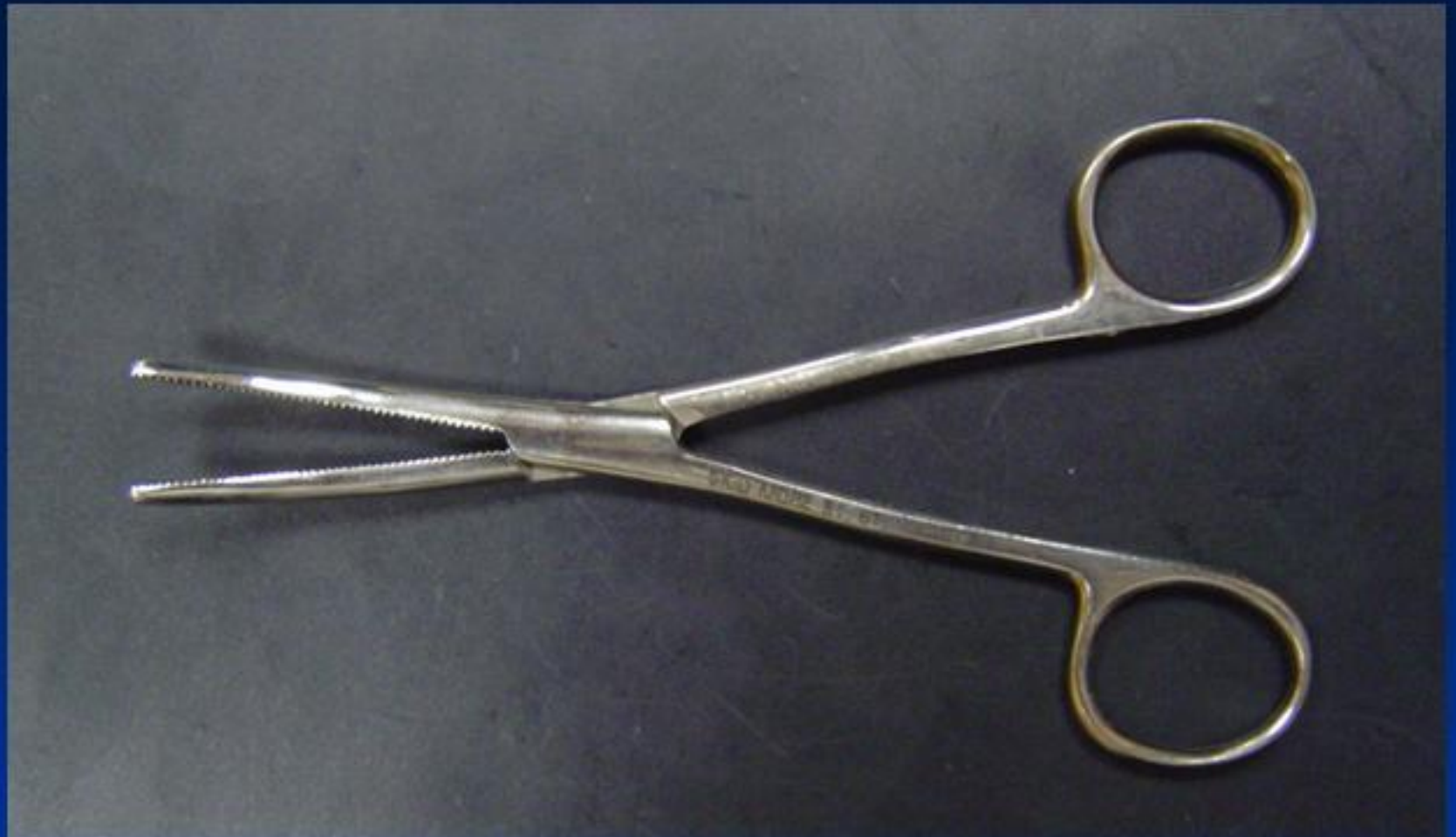

Sinus Forceps (Dressing)



Lane's Tissue Forceps



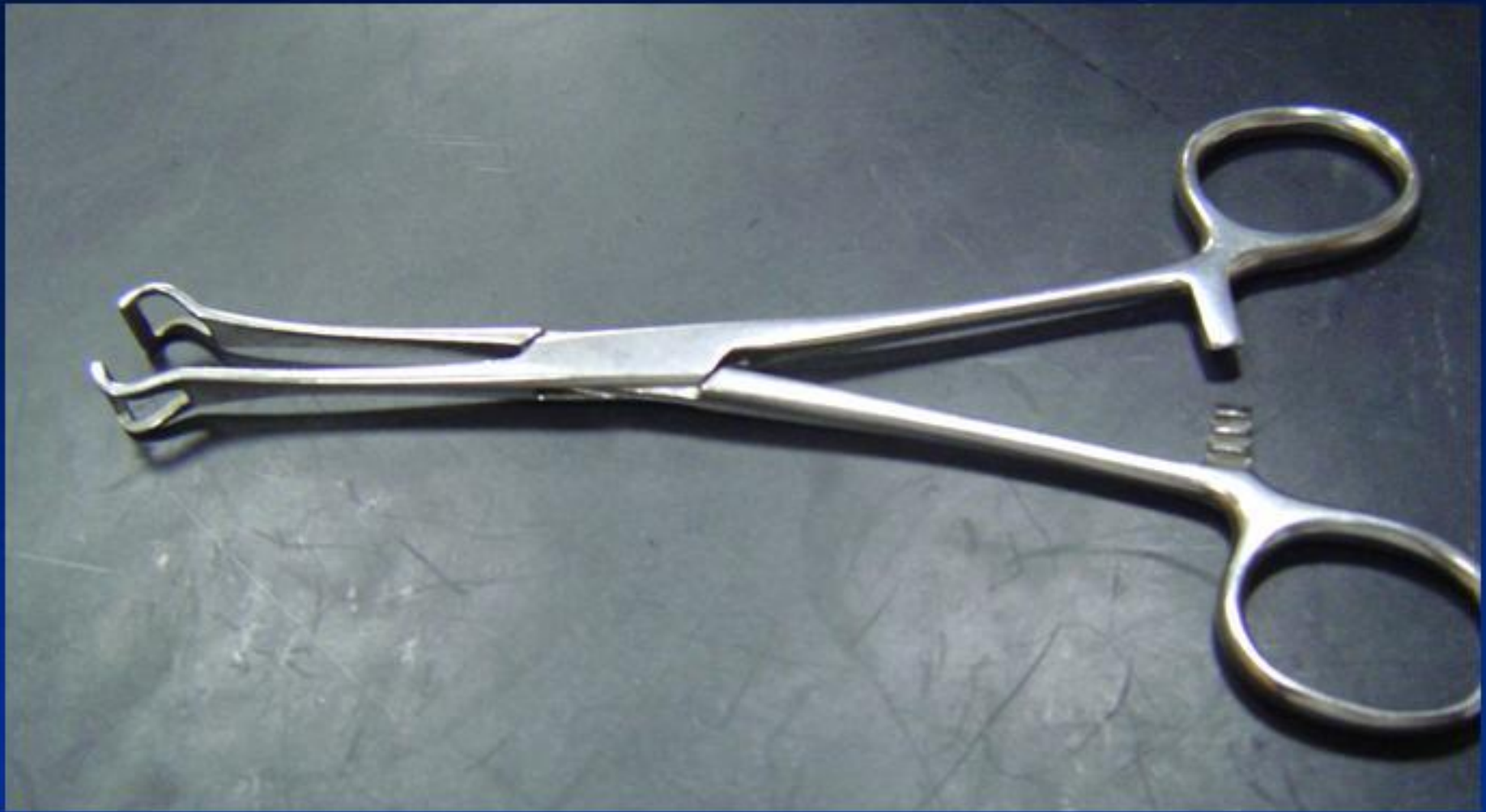

Babcock's Tissue Forceps

M. El Gindy



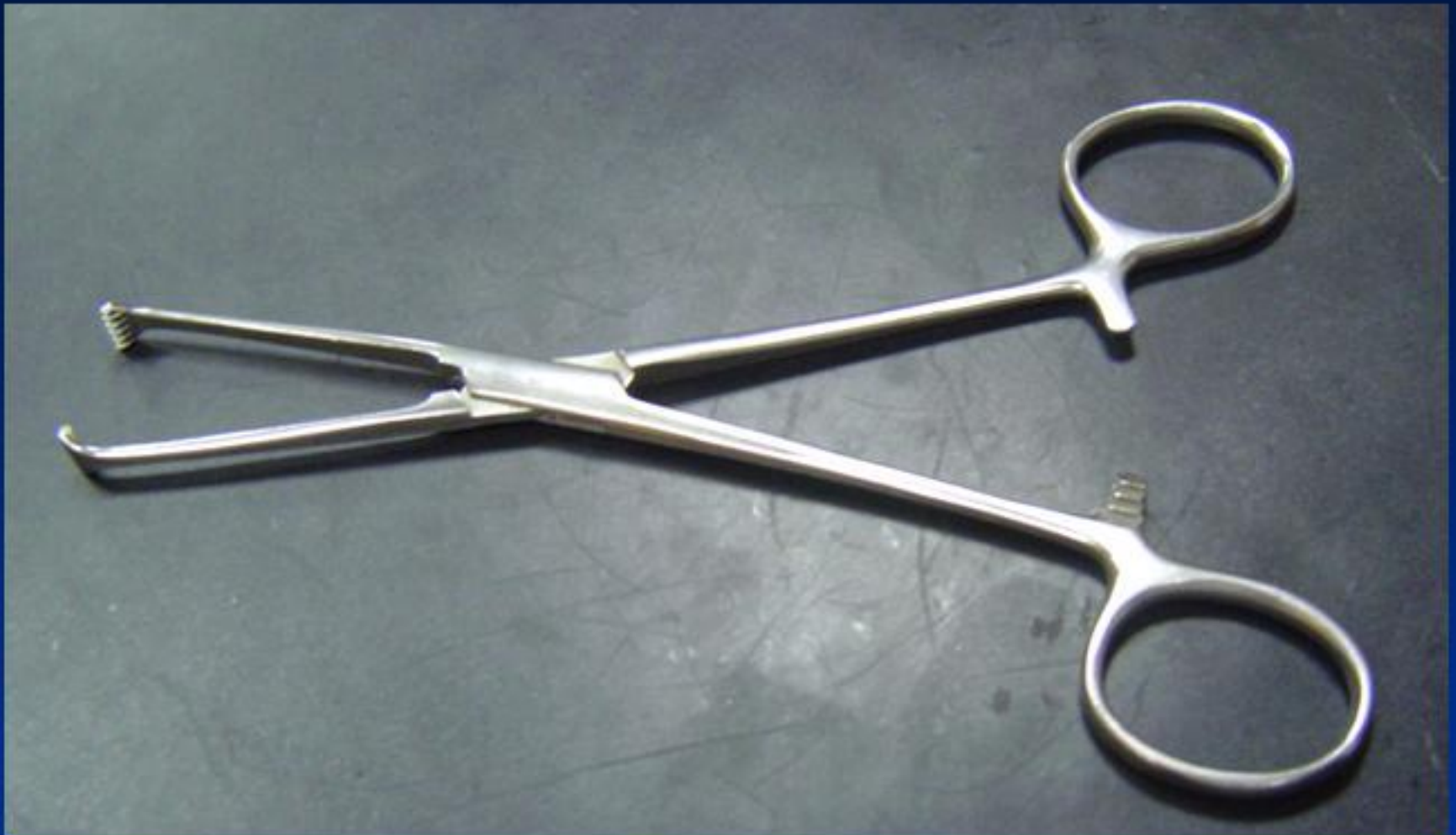

Allis's Tissue Forceps



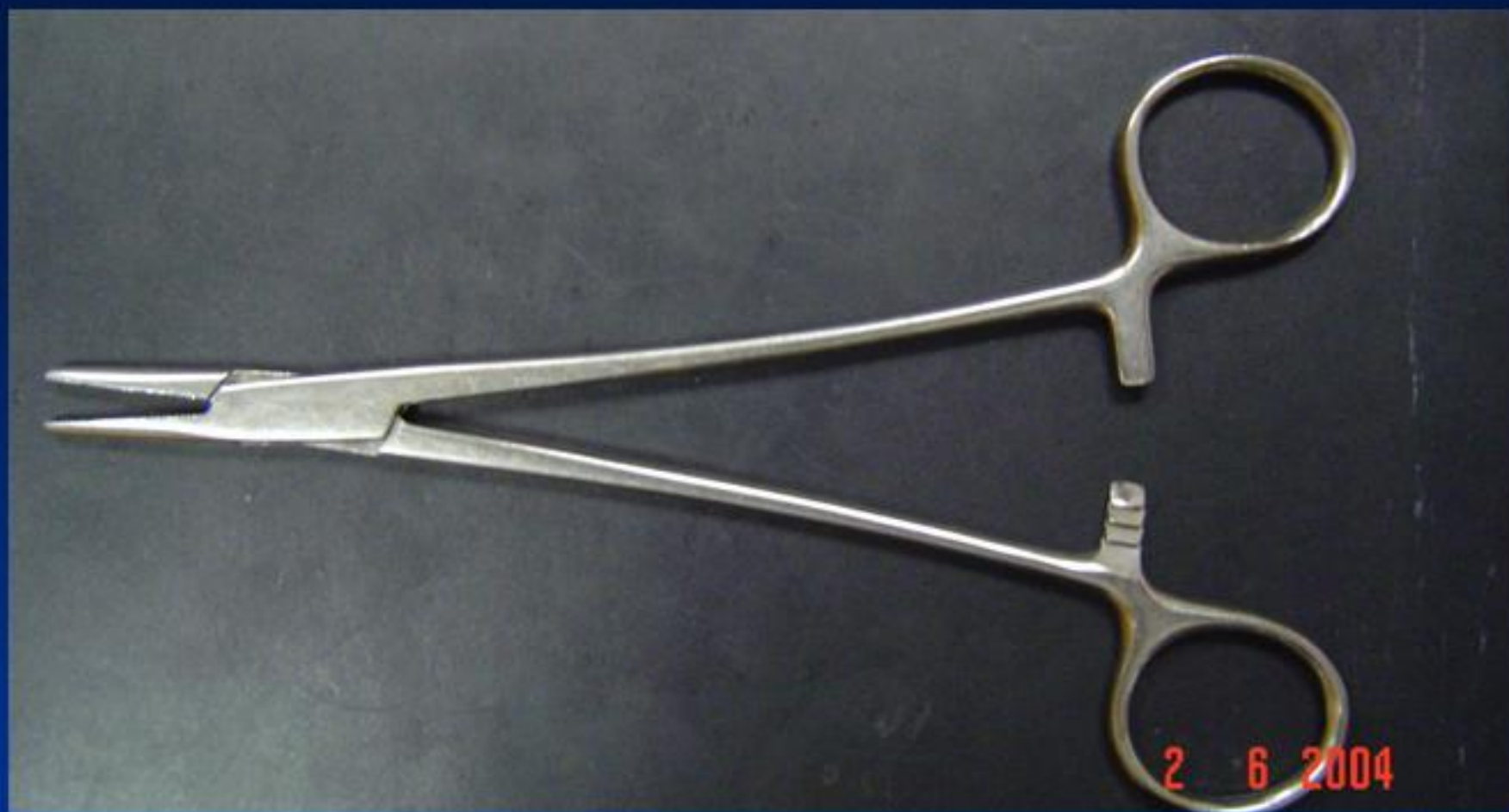

Needle Holder



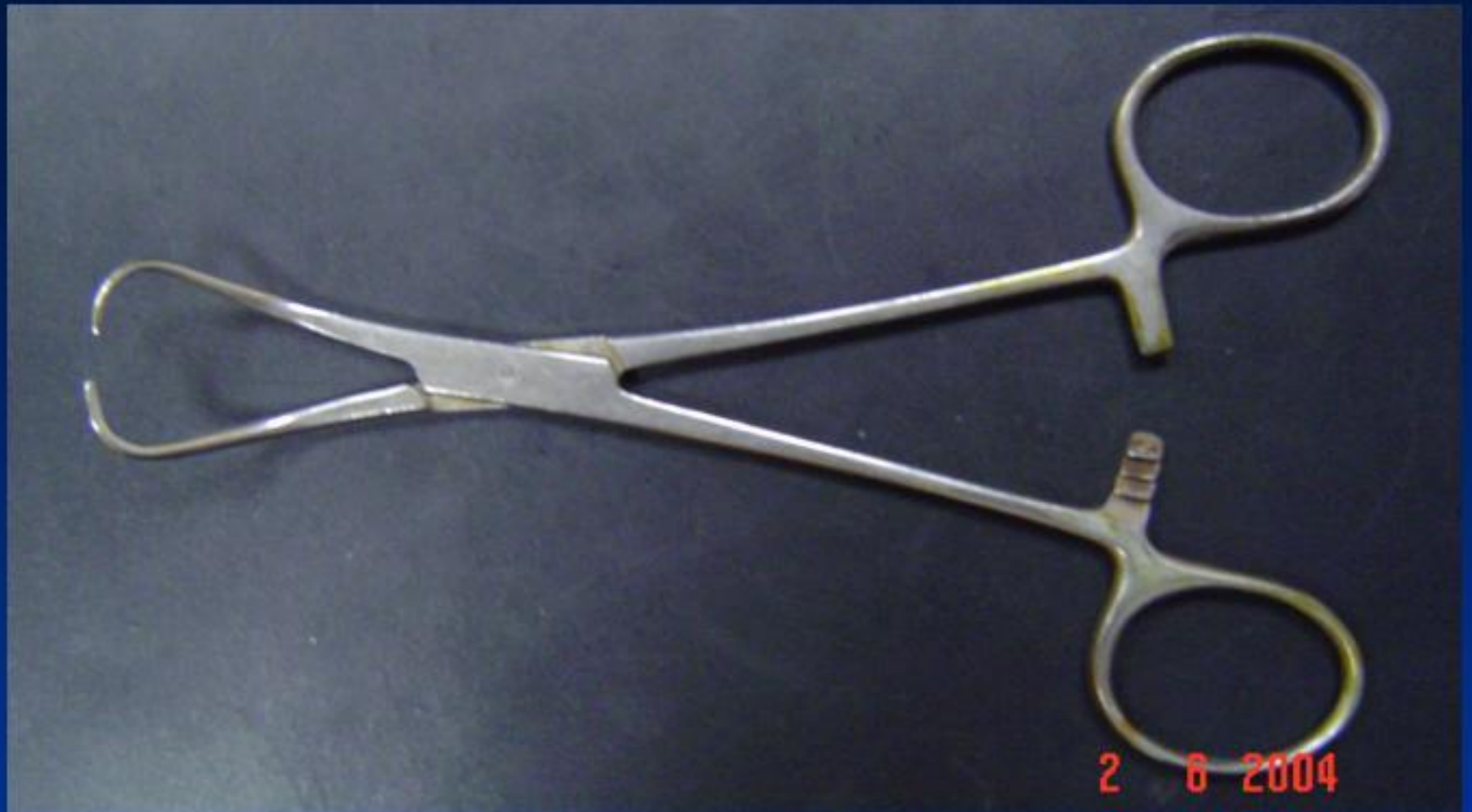

Towel Clip

Sponge holding forceps

M. El Gindy



Holding a sponge



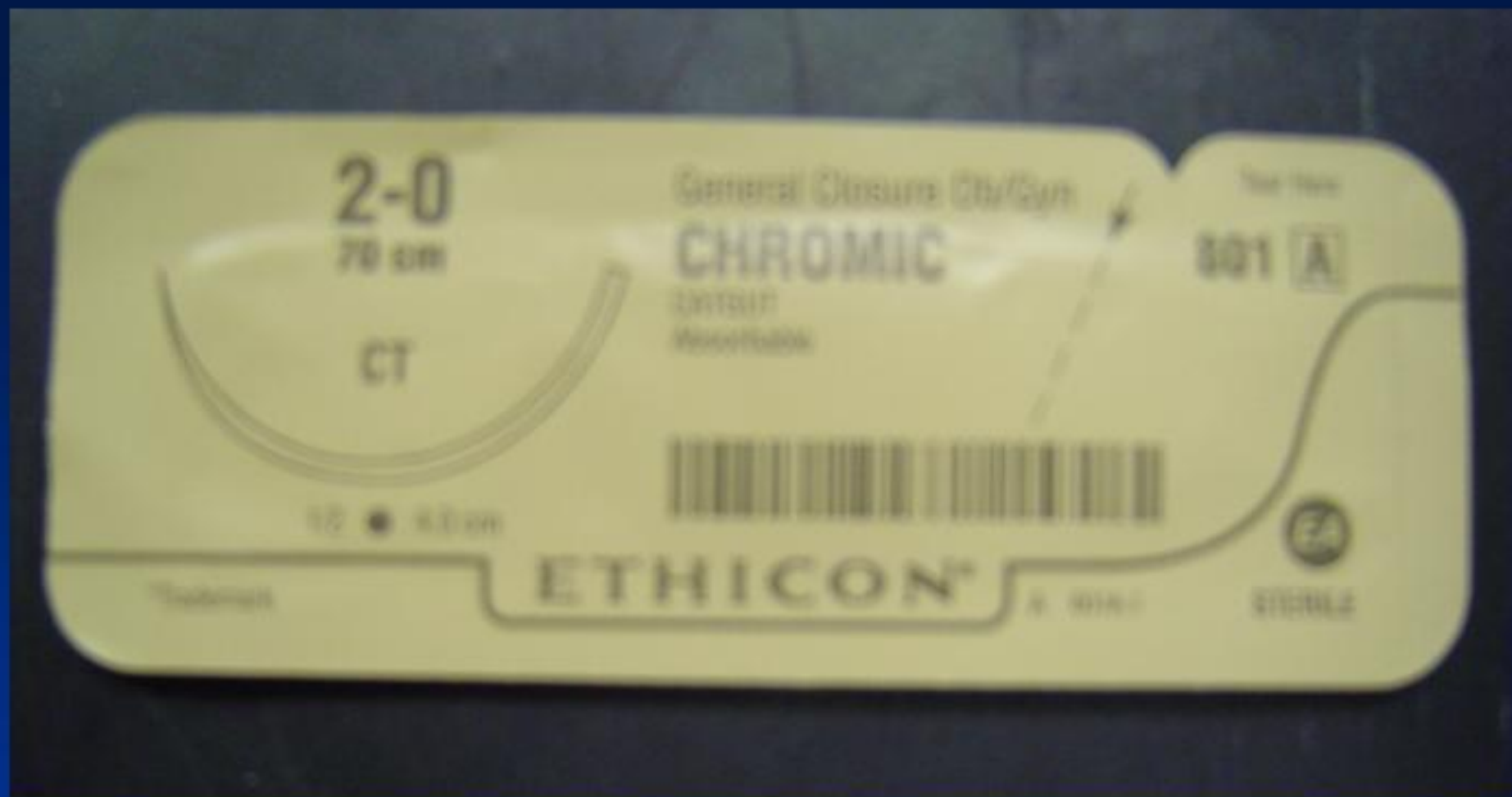

2/0 Chromic catgut on round needle



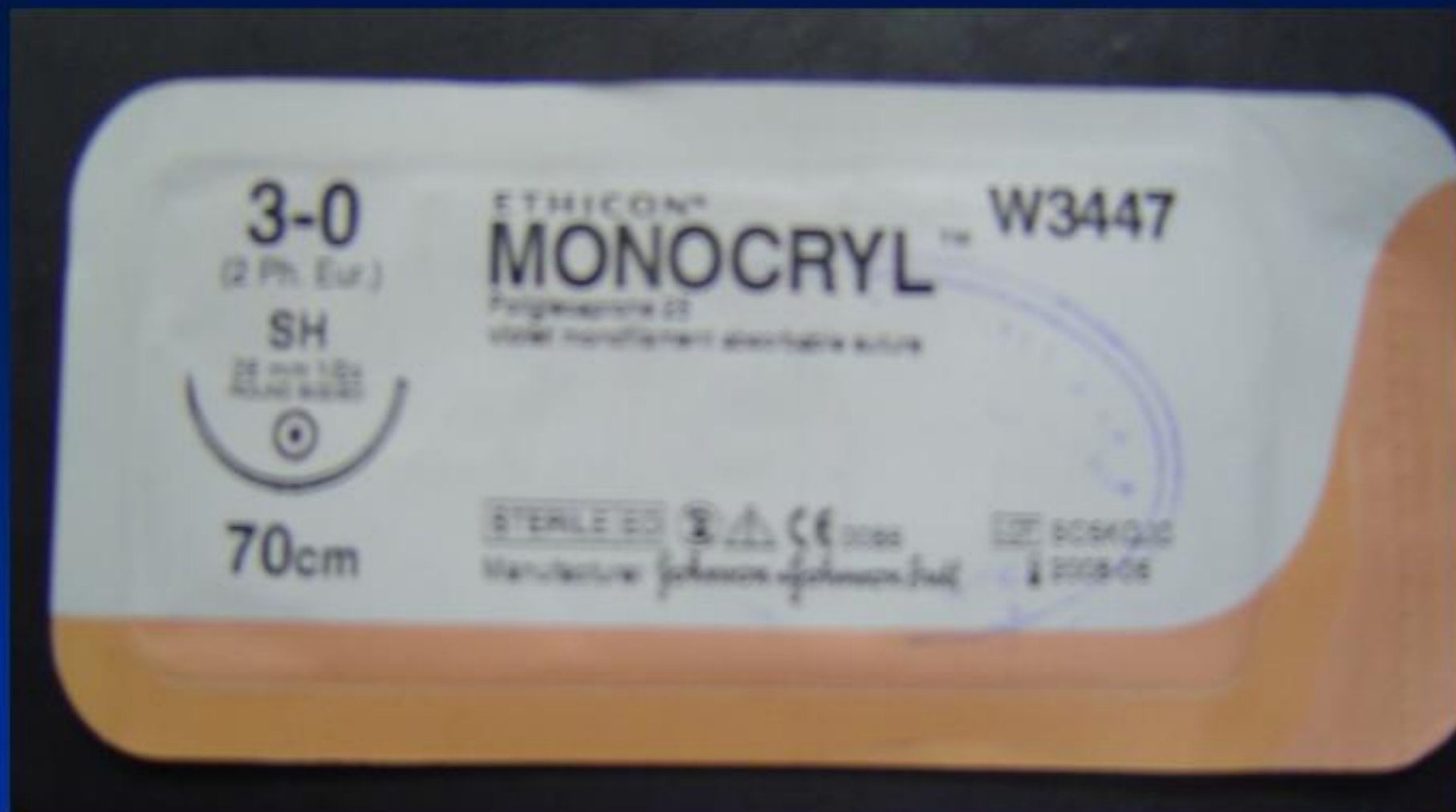

3/0 Synthetic absorbable
suture on round needle



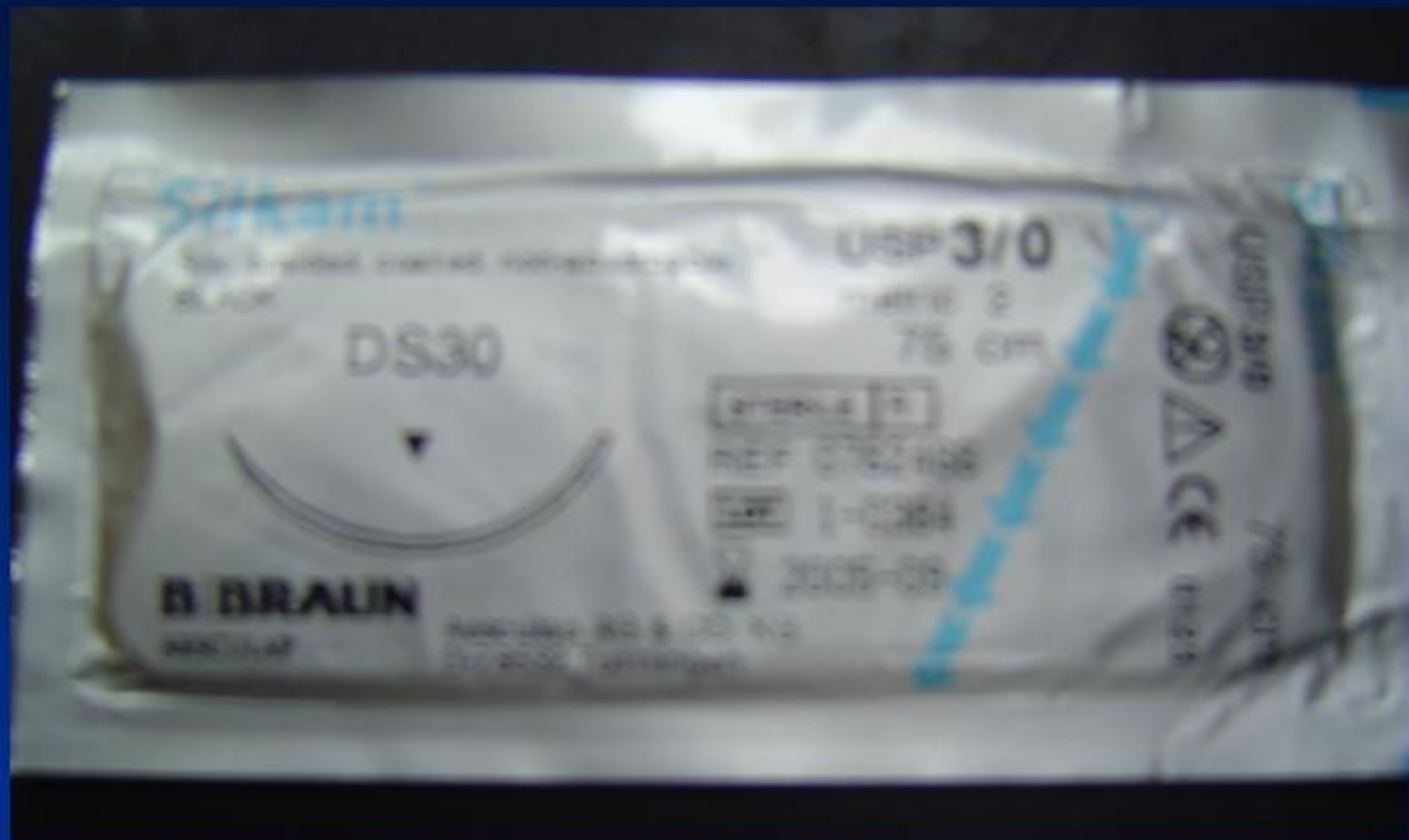

Synthetic non absorbable
suture on cutting needle



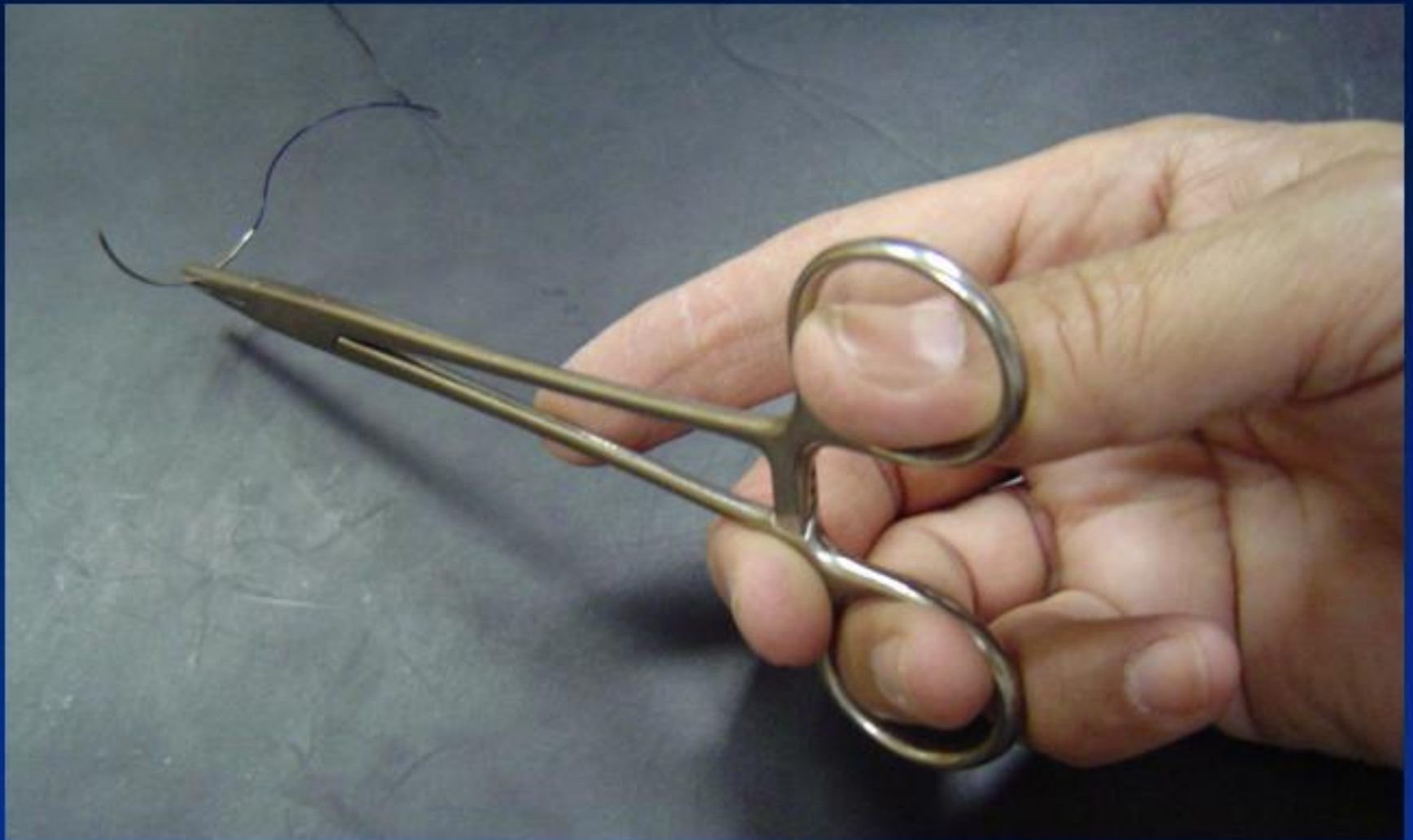

How to hold the needle holder

M. El Gindy

Towel (Abdominal)



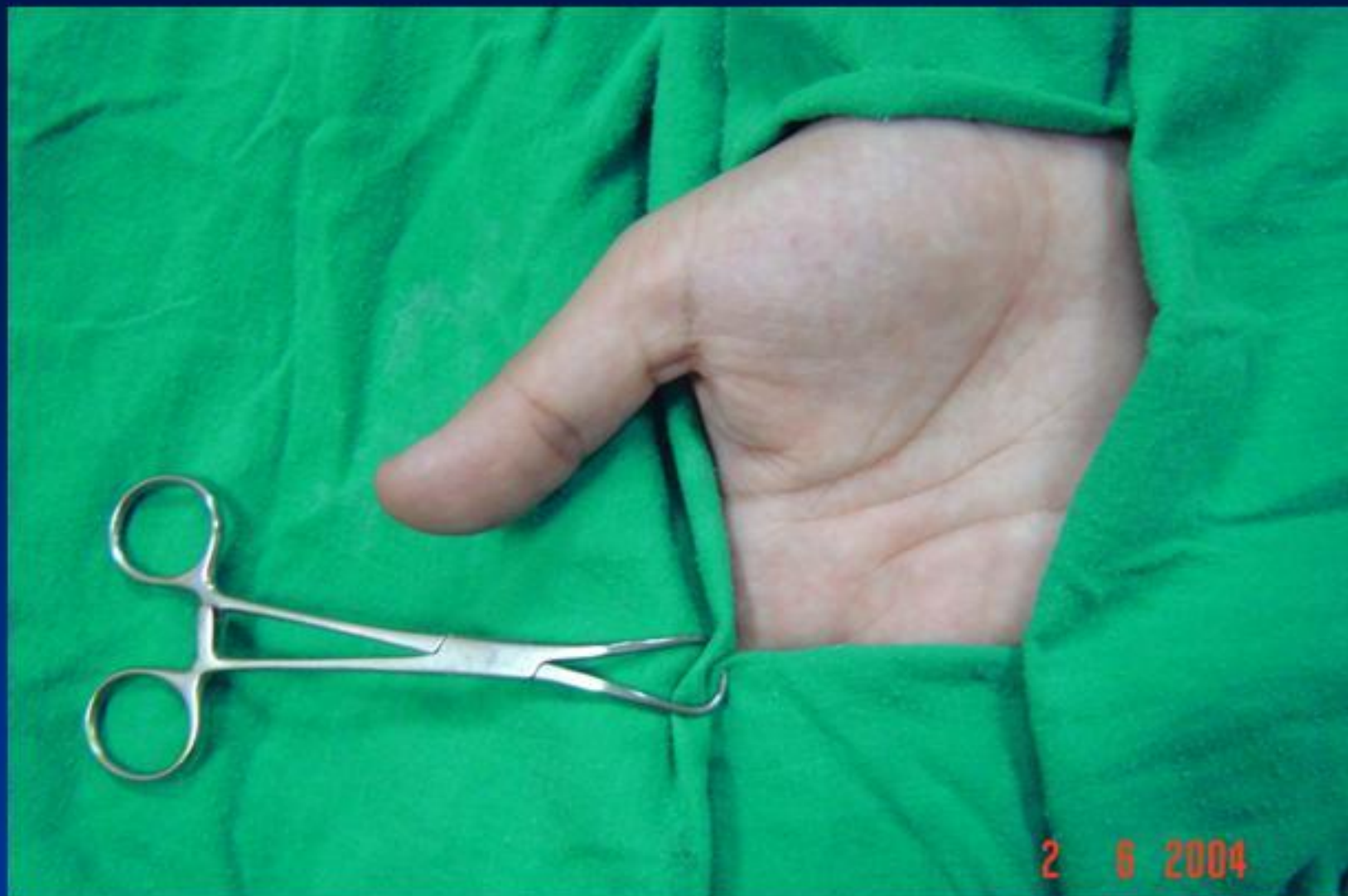

Towel clip in place

M. El Gindy



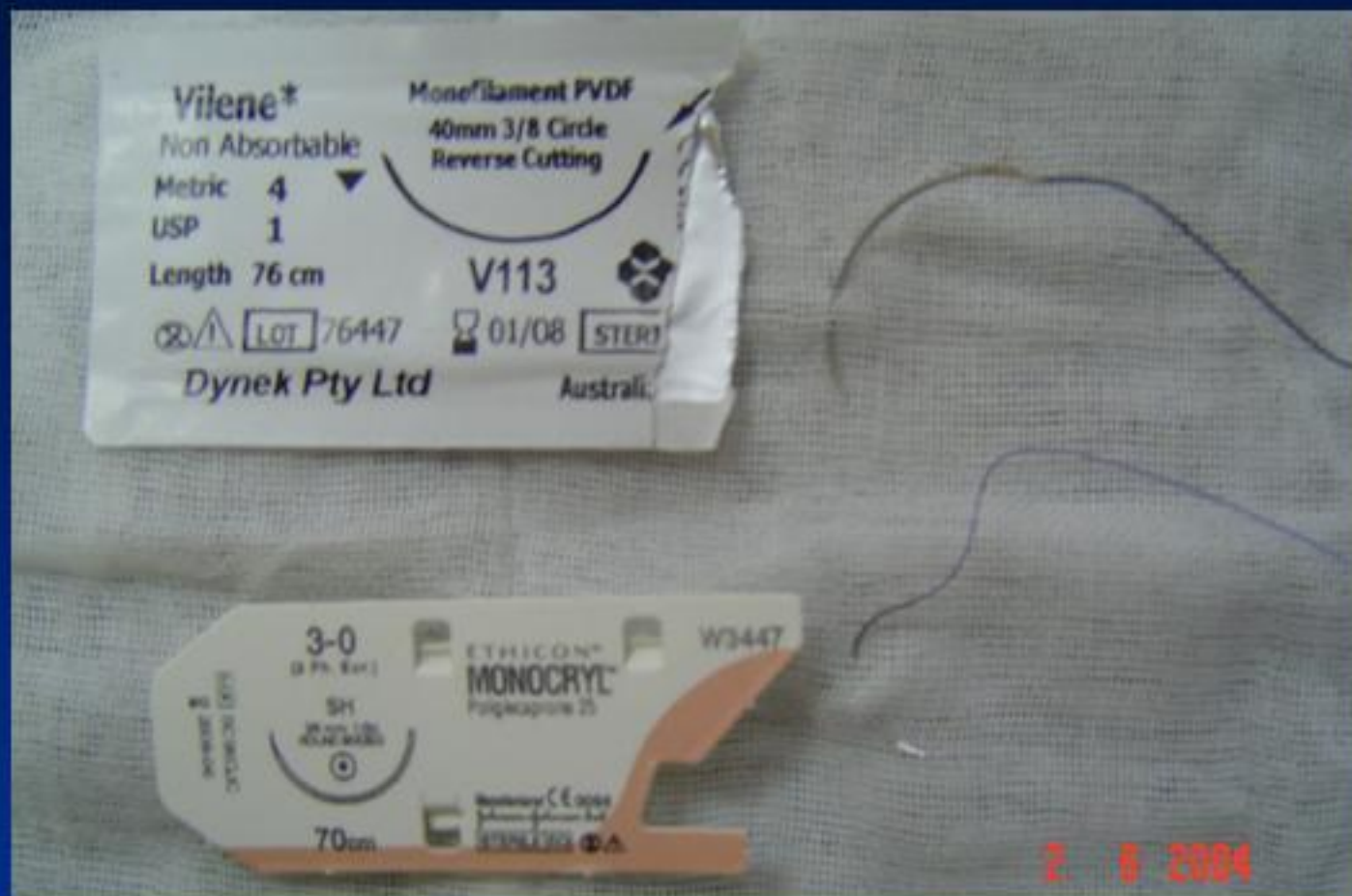

Thickness of sutures

3 2 1 0 2/0 3/0 → 8/0

Thicker ←

→ Thinner

M. El Gindy



Redi- vac Proximal part

M. El Gindy

Redi- vac complete

M. El Gindy



Rubber or plastic corrugated drain

Rectal tube

Urine Bag

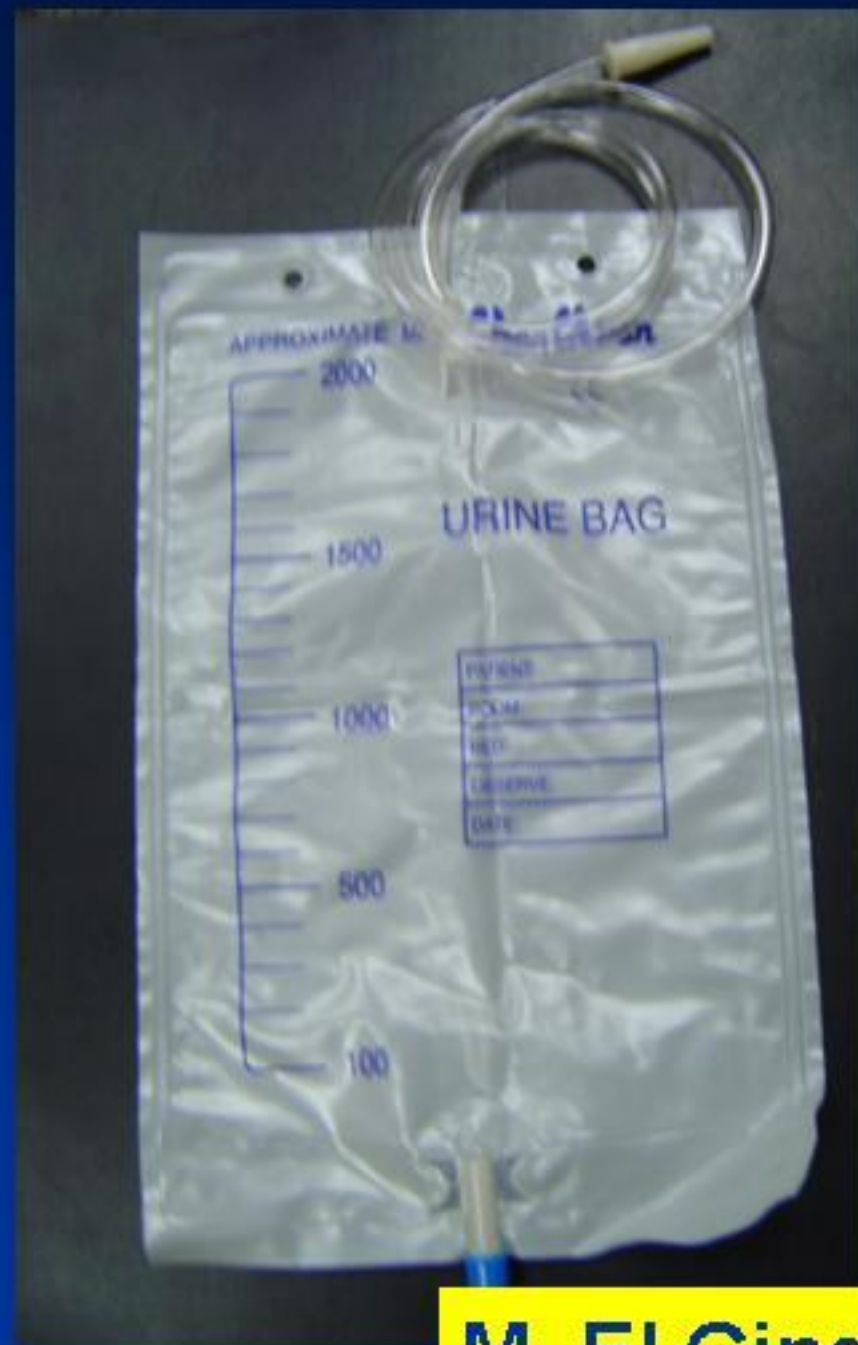

M. El Gindy



Ryle's naso-gastric tube

M. El Gindy



Sengstaken Tri lumenal tube

M. El Gindy



Non- crushing (occlusive) clamp for intestines

M. El Gindy



Non - crushing intestinal clamp (curved)

M. El Gindy



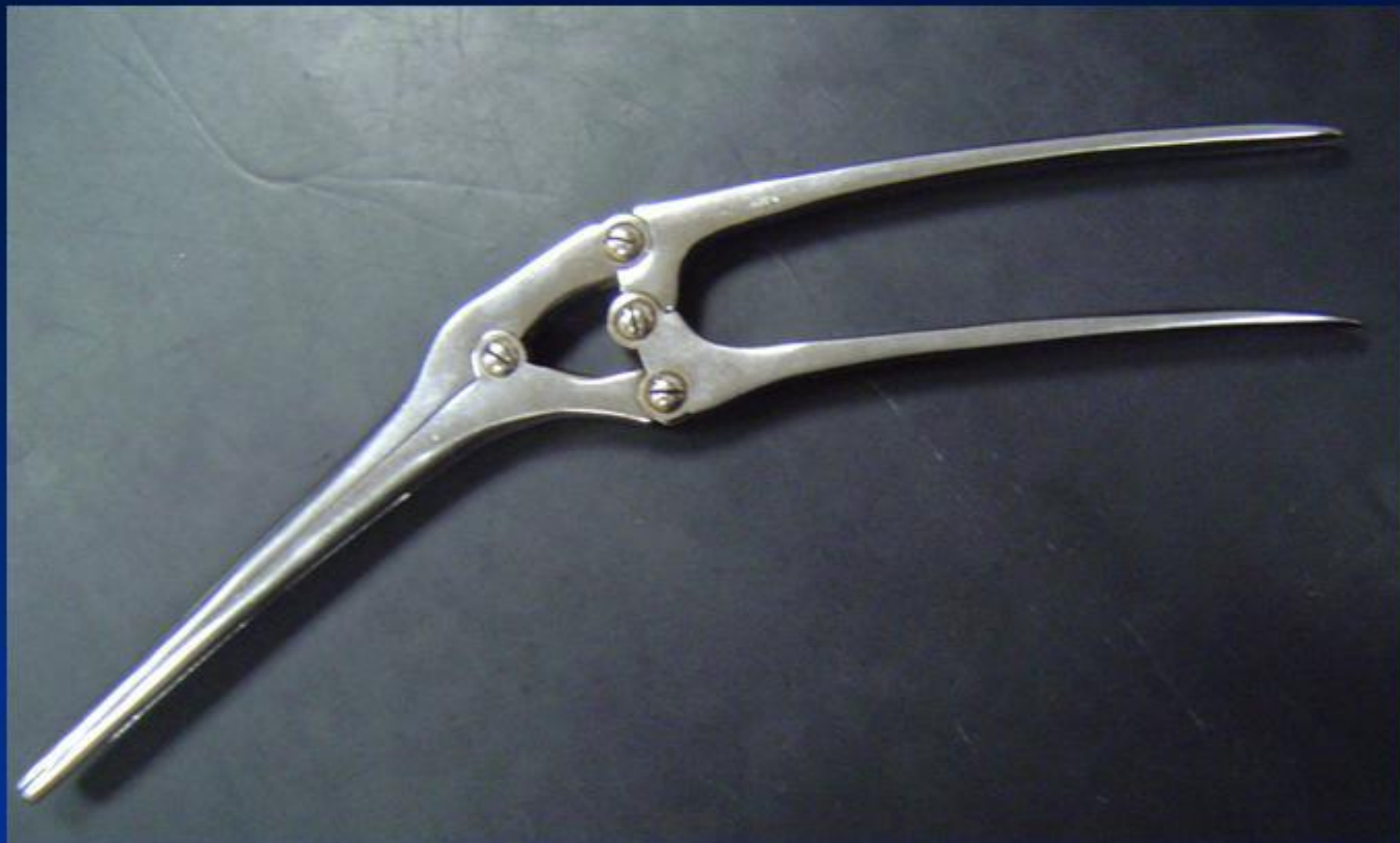

Crushing (payr's) intestinal clamp

M. El Gindy



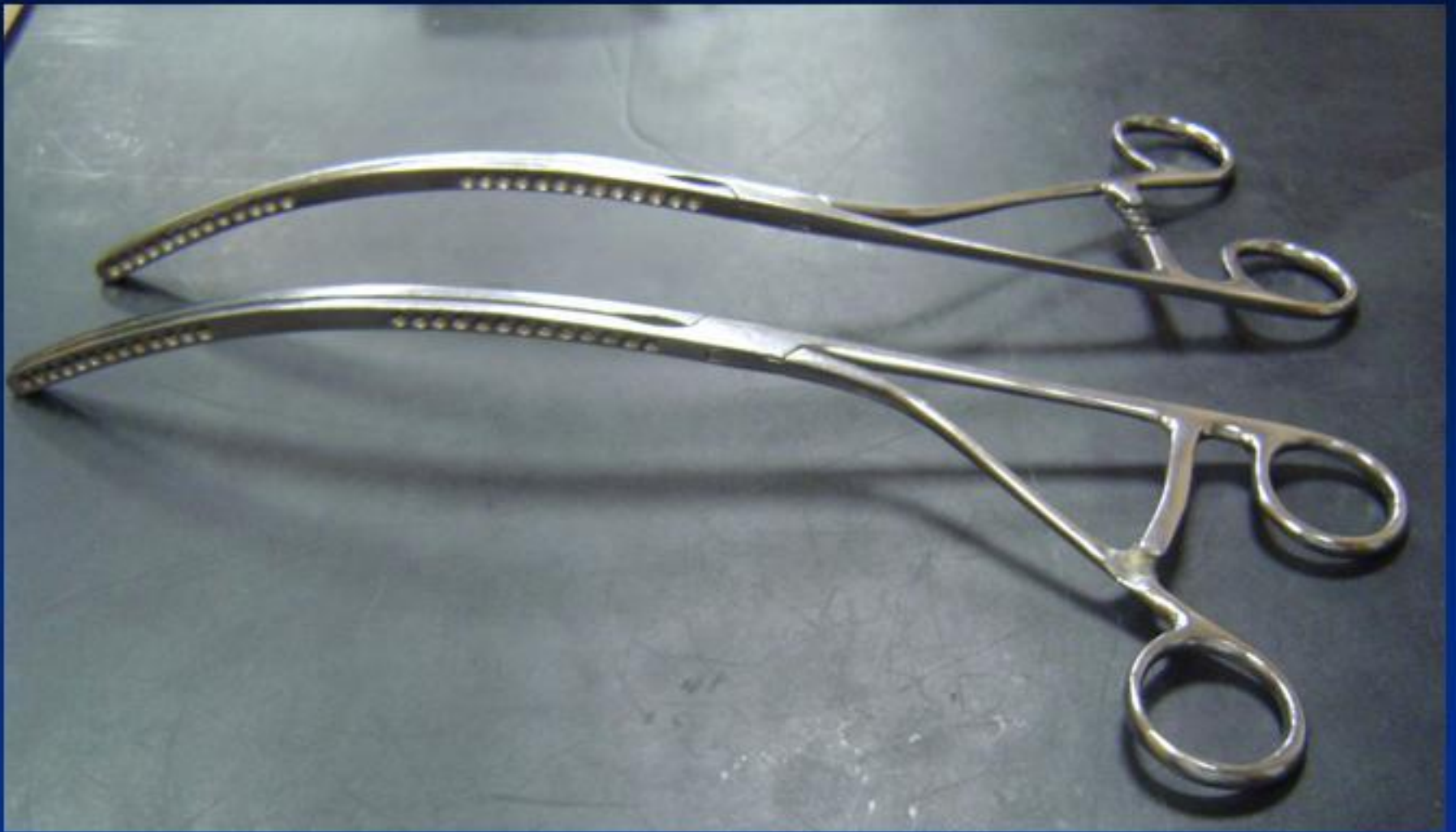

Twin – clamp for gastro – J. anastomosis

M. El Gindy



Twin – clamp located together



Cholesterol gall stone



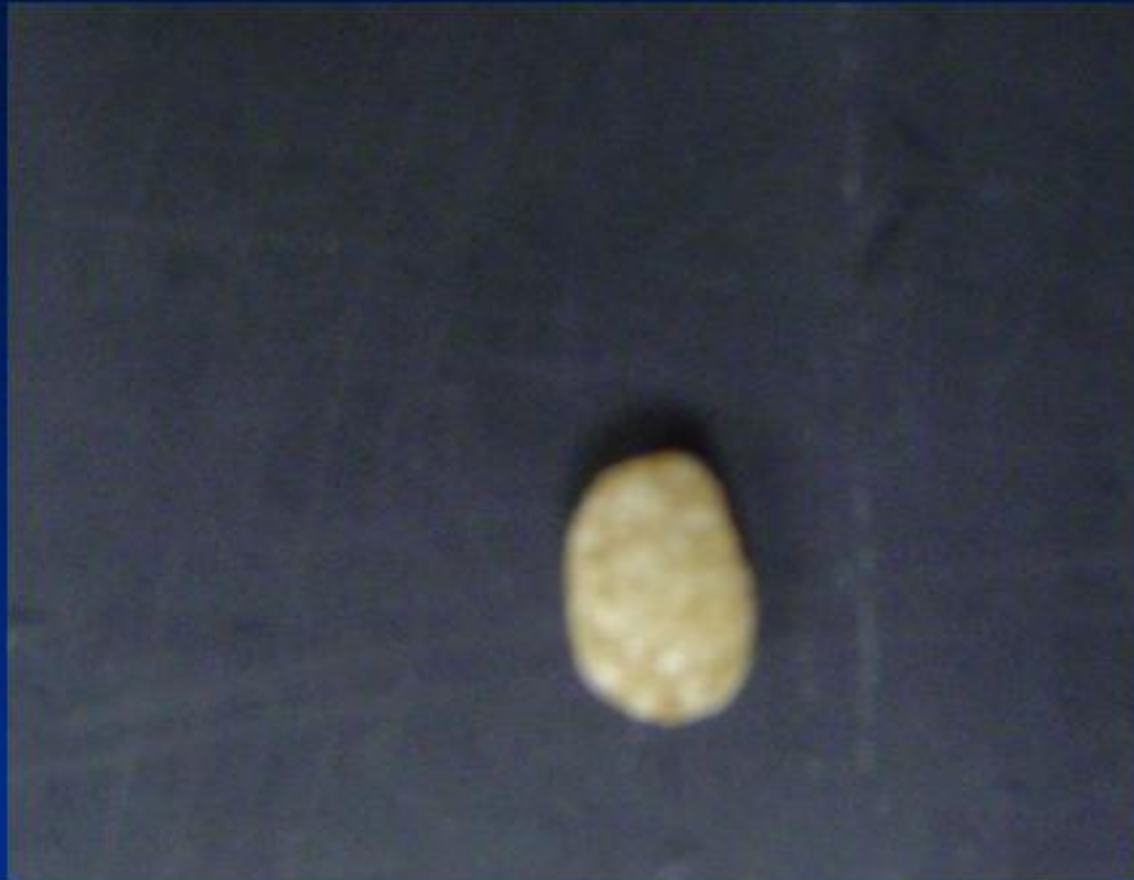

Solitary cholesterol stone



Salivary cholesterol stone



Nixed gall stones



Pigment stones

M. El Gindy

Gall bladder with
mixed stones





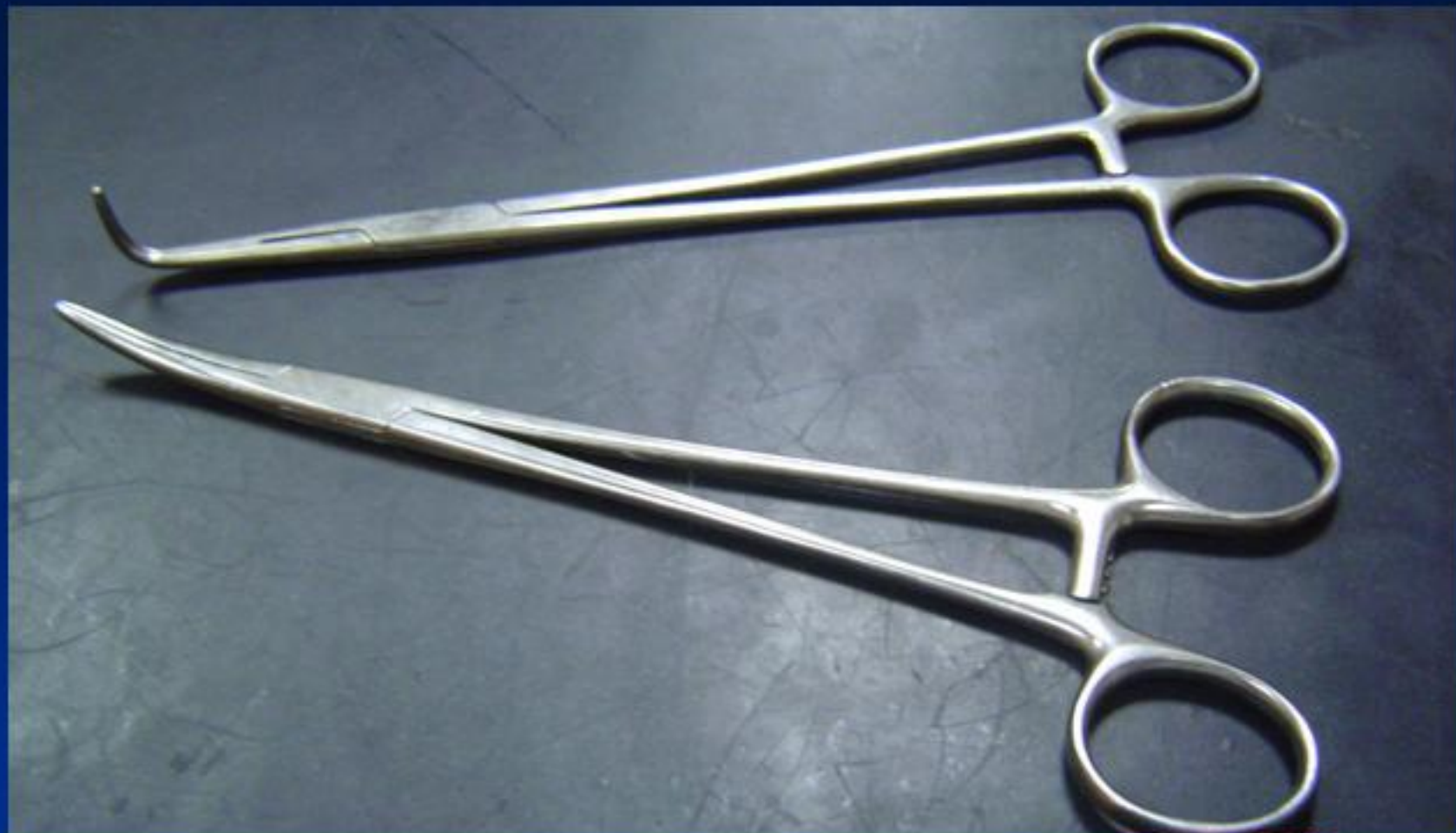

Cholecystectomy Clamps (Moynihan)

- Rt. Angled
- Curved



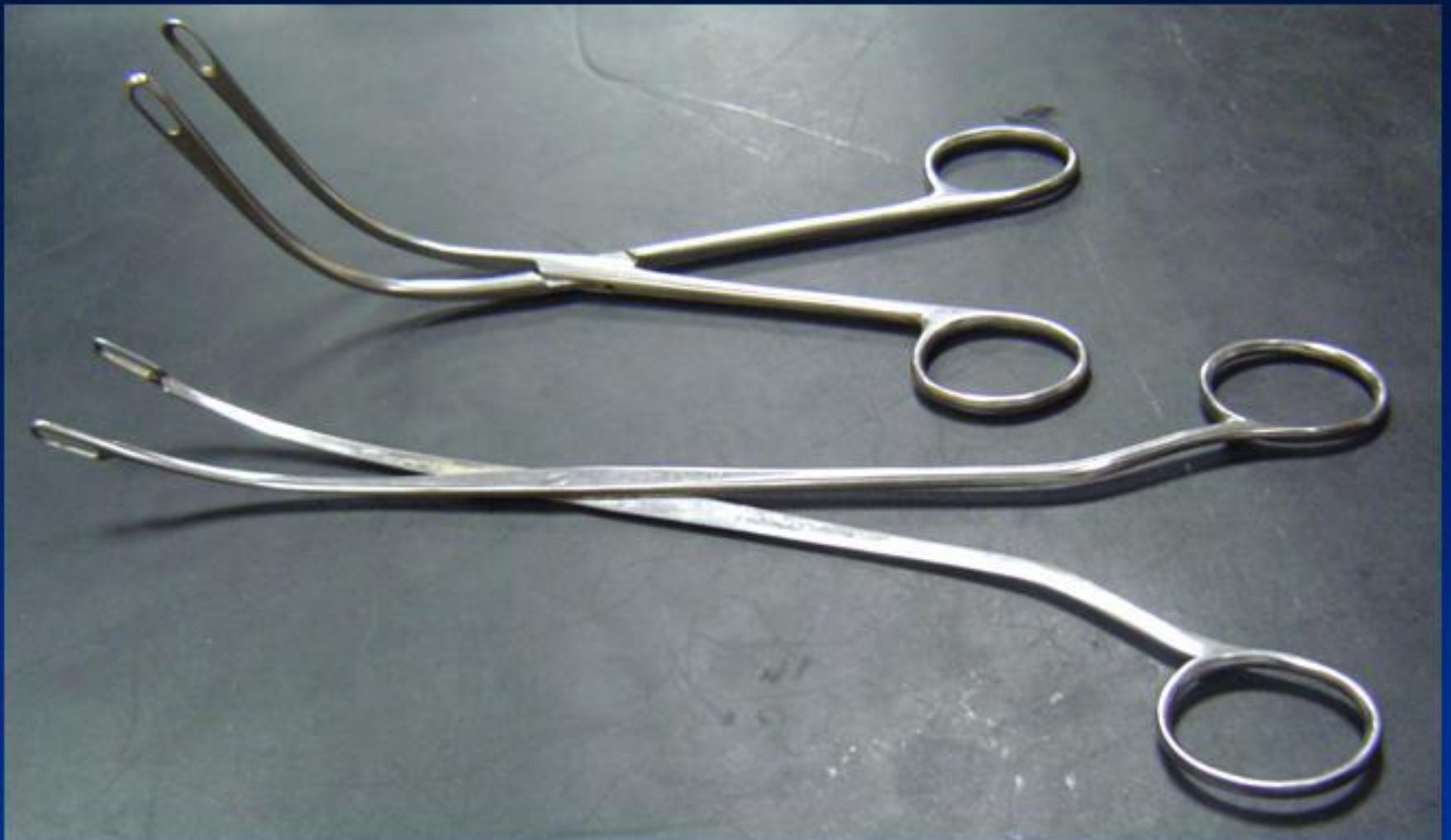

Stone Forceps Curved
(Desjardin)

Stone Forceps Rt. Angled

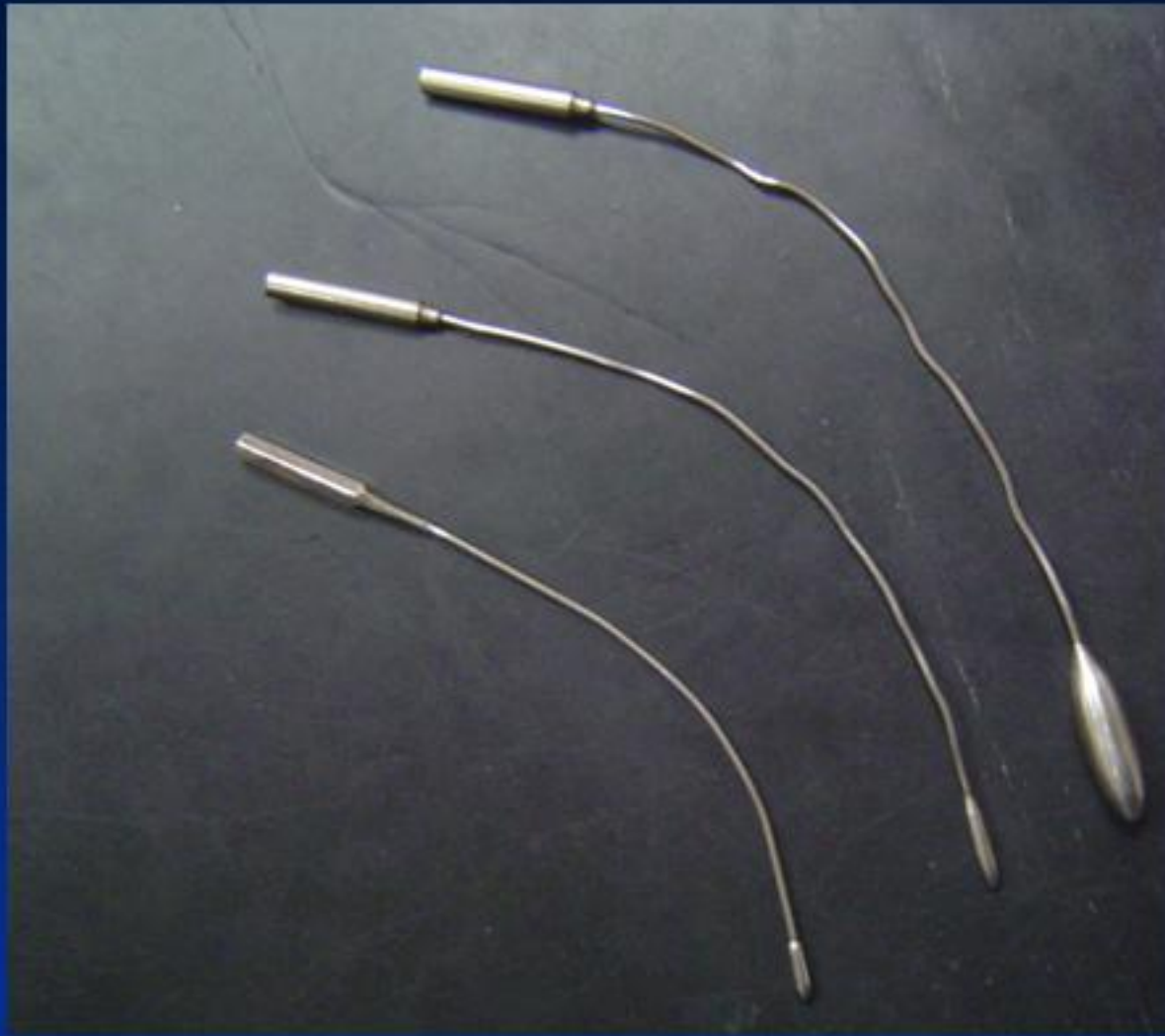

Bile duct dilator (Bakes)

Metal dilators for urethral and ureteric strictures



T. Tube



M. El Gindy



Procto scope

Obturator is out of the proctoscope



Biopsy forceps

M. El Gindy



Colostomy Bag

Colostomy Bag

M. El Gindy

Nelaton catheter



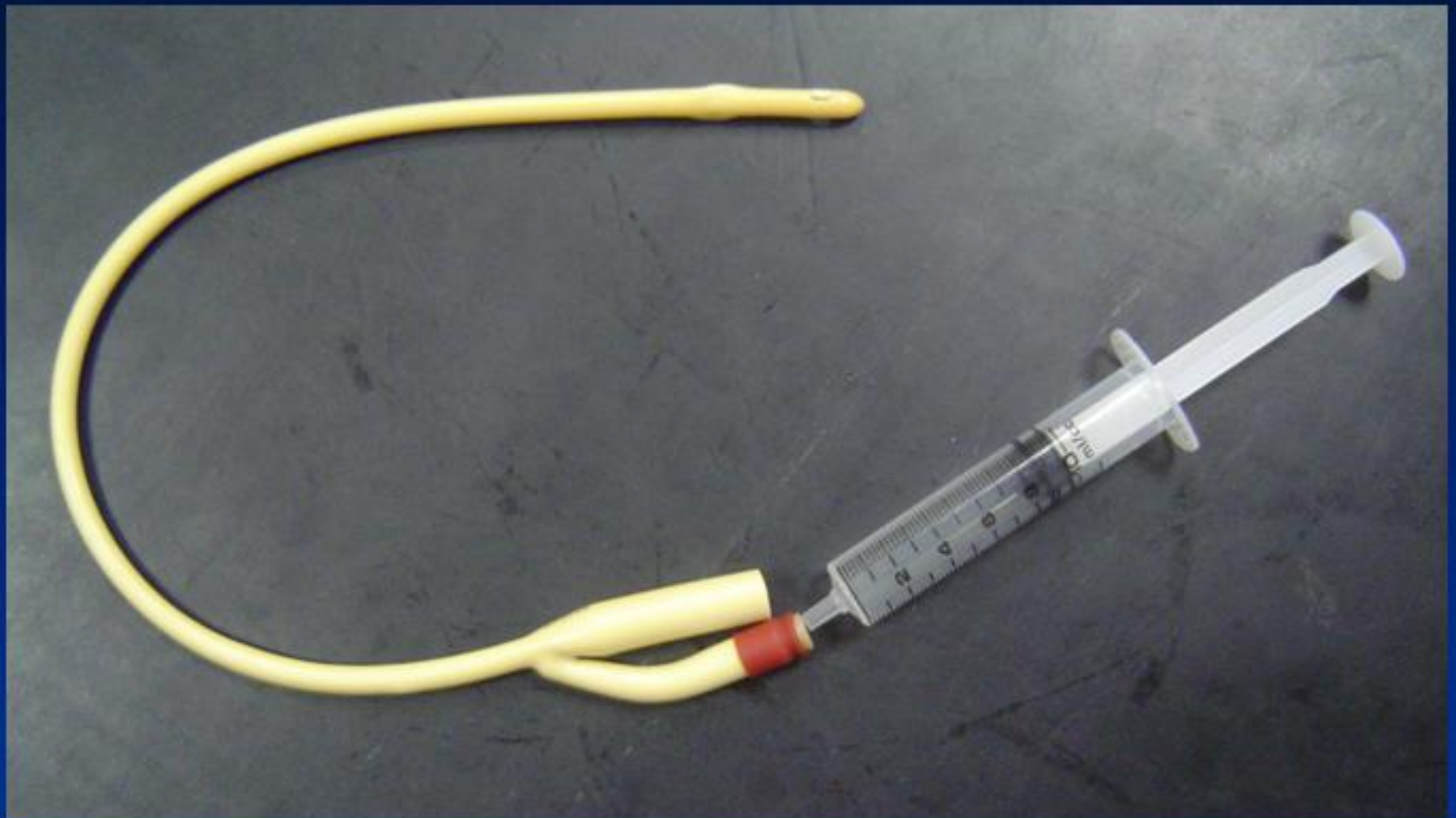

Foley's catheter

M. El Gindy

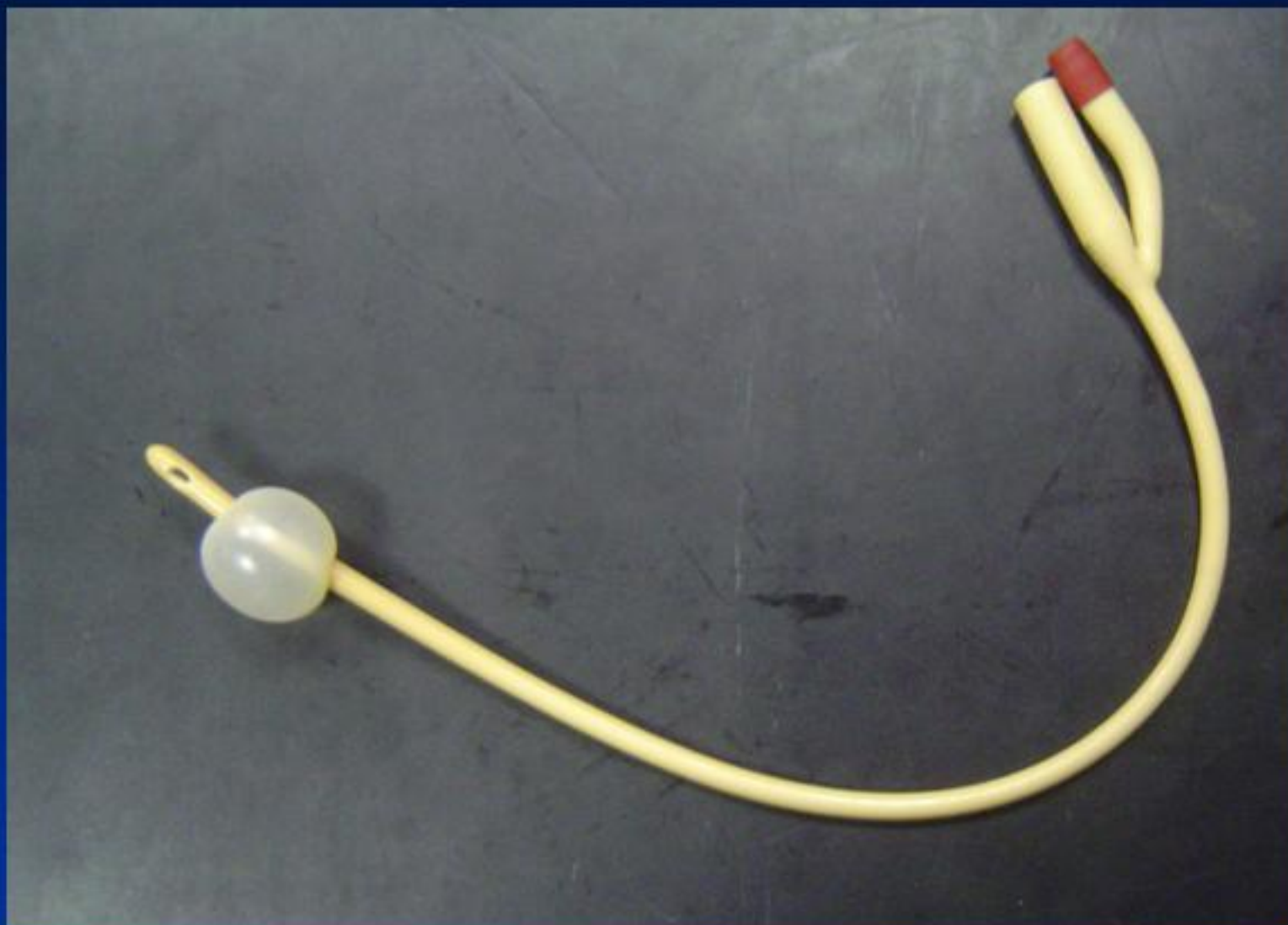

Foley's catheter inflated balloon

De- pezzor self retaining catheter

M. El Gindy

Vein stripper



Vein stripper Handle in place

M. El Gindy



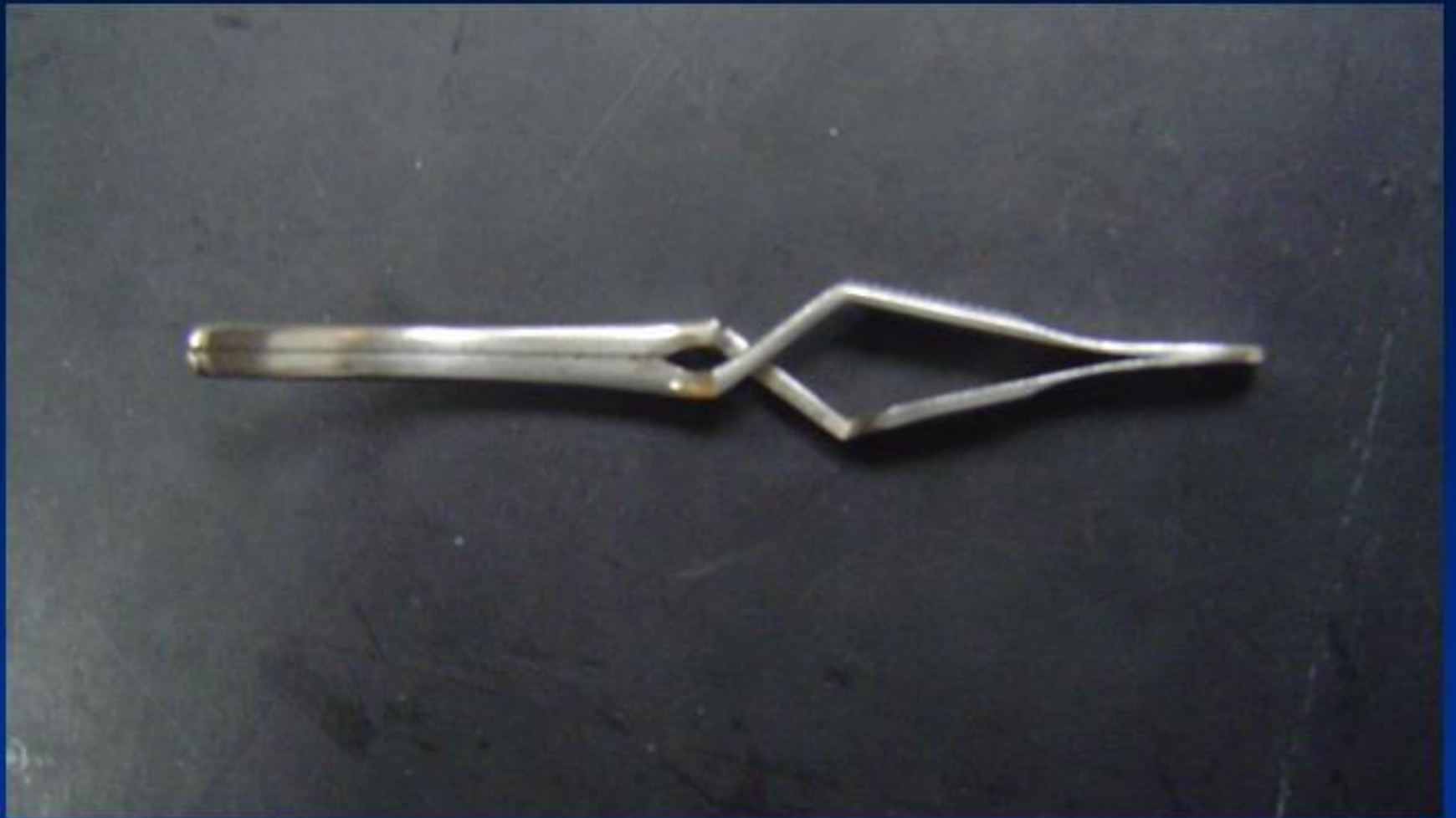

Bulldog occlusive arterial clamp



Bulldog clamp opened

M. El Gindy



Satinsky's Vena Cava clamp



How Satinsky's clamp used on I.V.C.

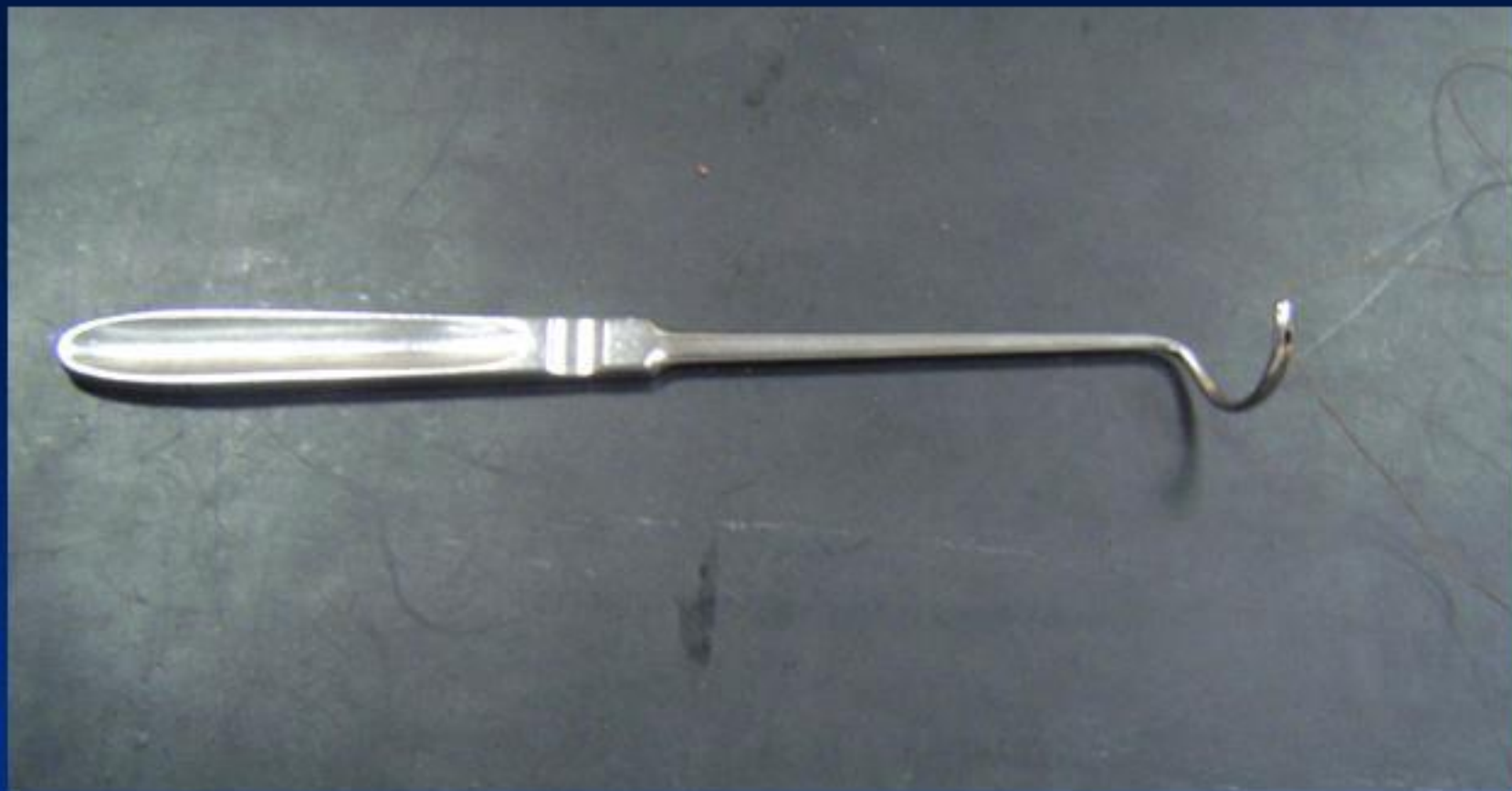

Aneurysm needle



Passage of a Ligature

M. El Gindy



Passage of a ligature

M. El Gindy



Ligature is in place

M. El Gindy



Periosteal elevator



Doyen's raspatory



Rib shear



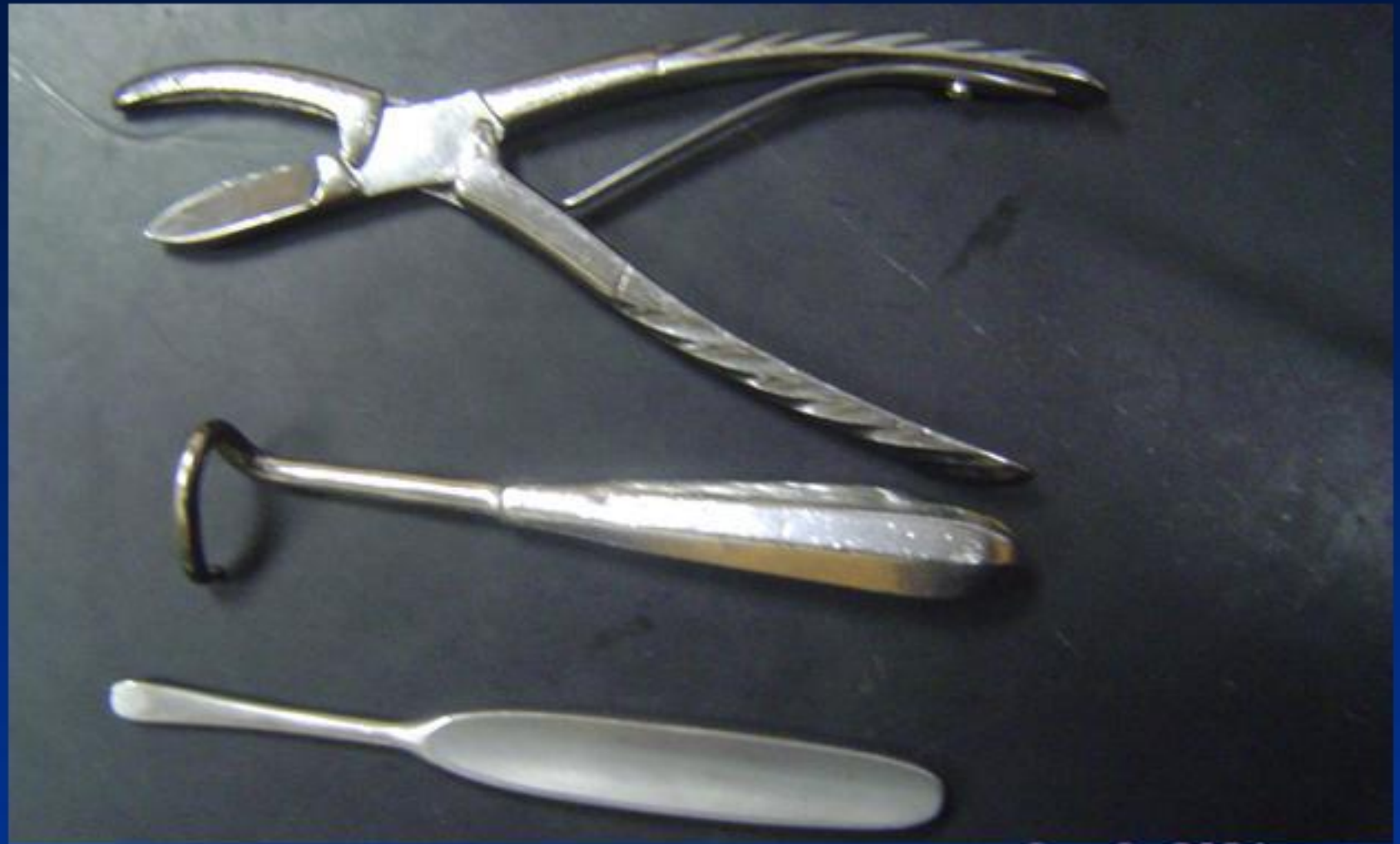

Instruments used in rib resection

M. El Gindy



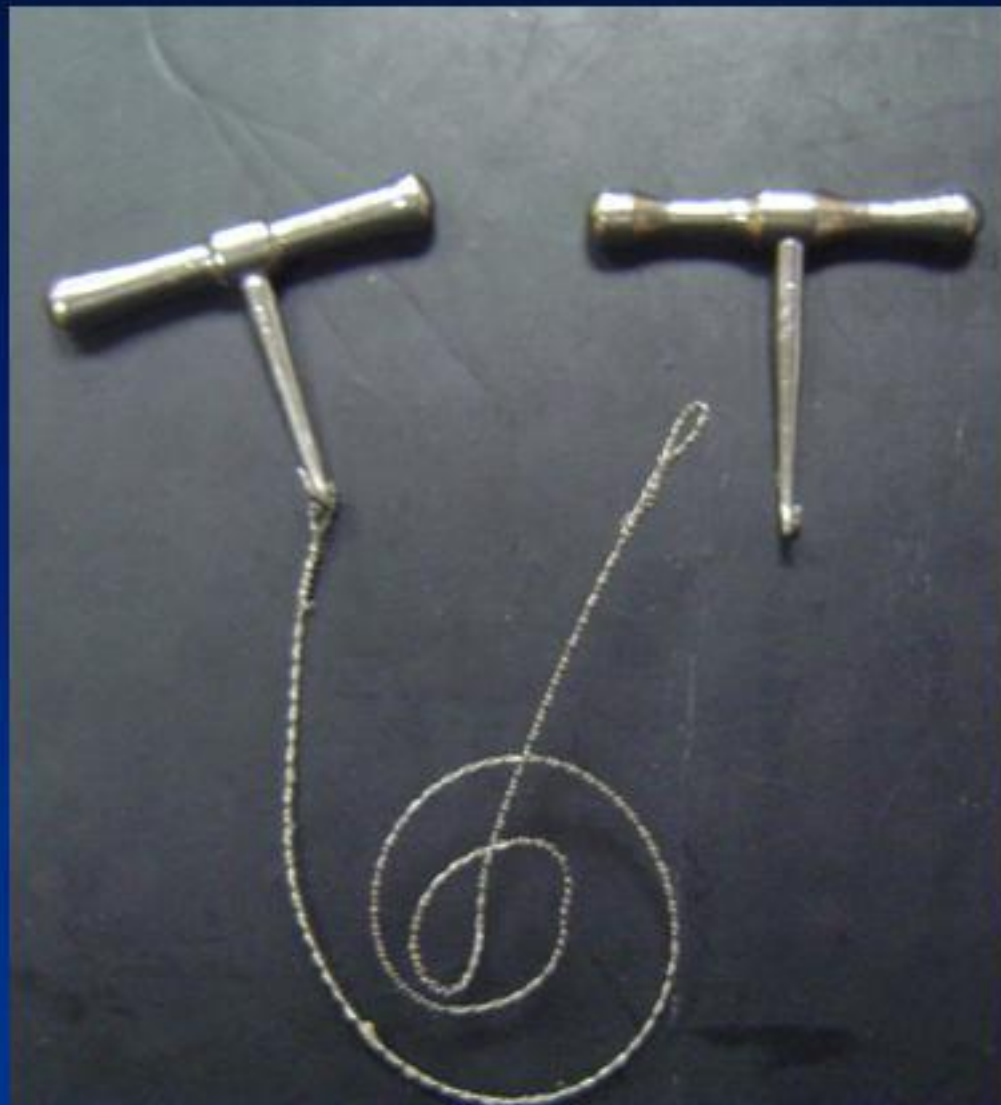

Gigli's saw



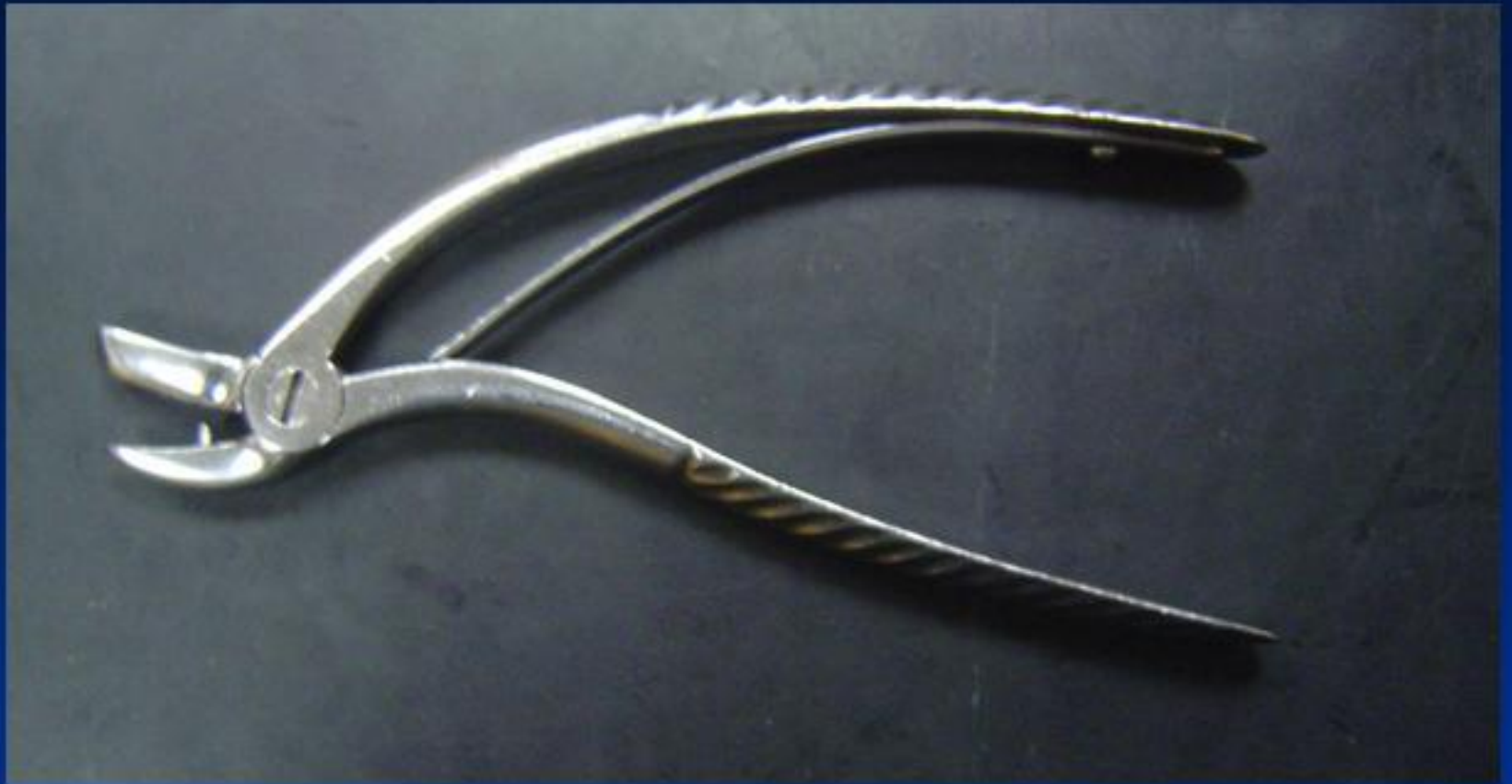

Skull rongeur (Bone nibbling)



Skull rongeur



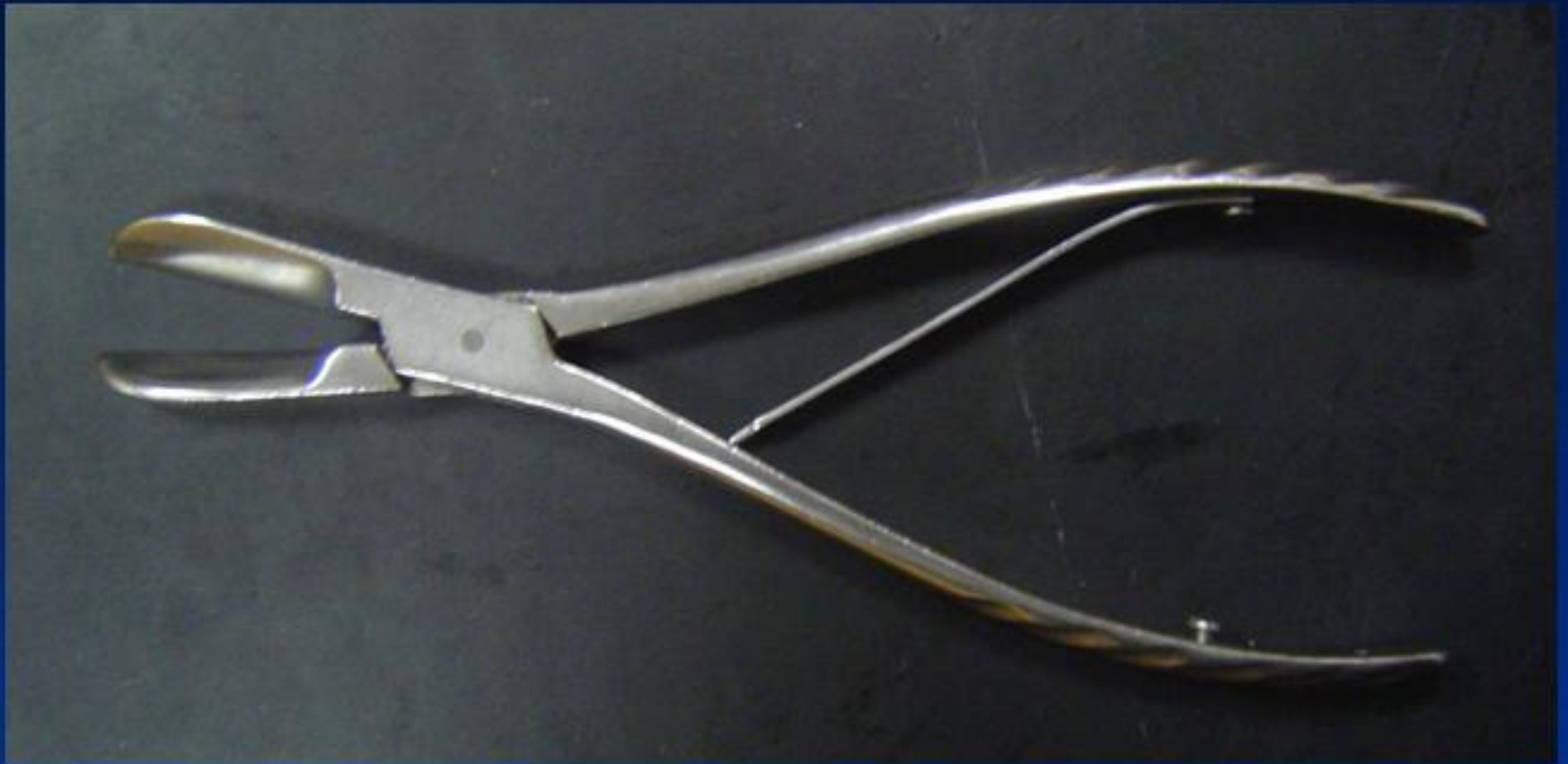

Bone cutting forceps



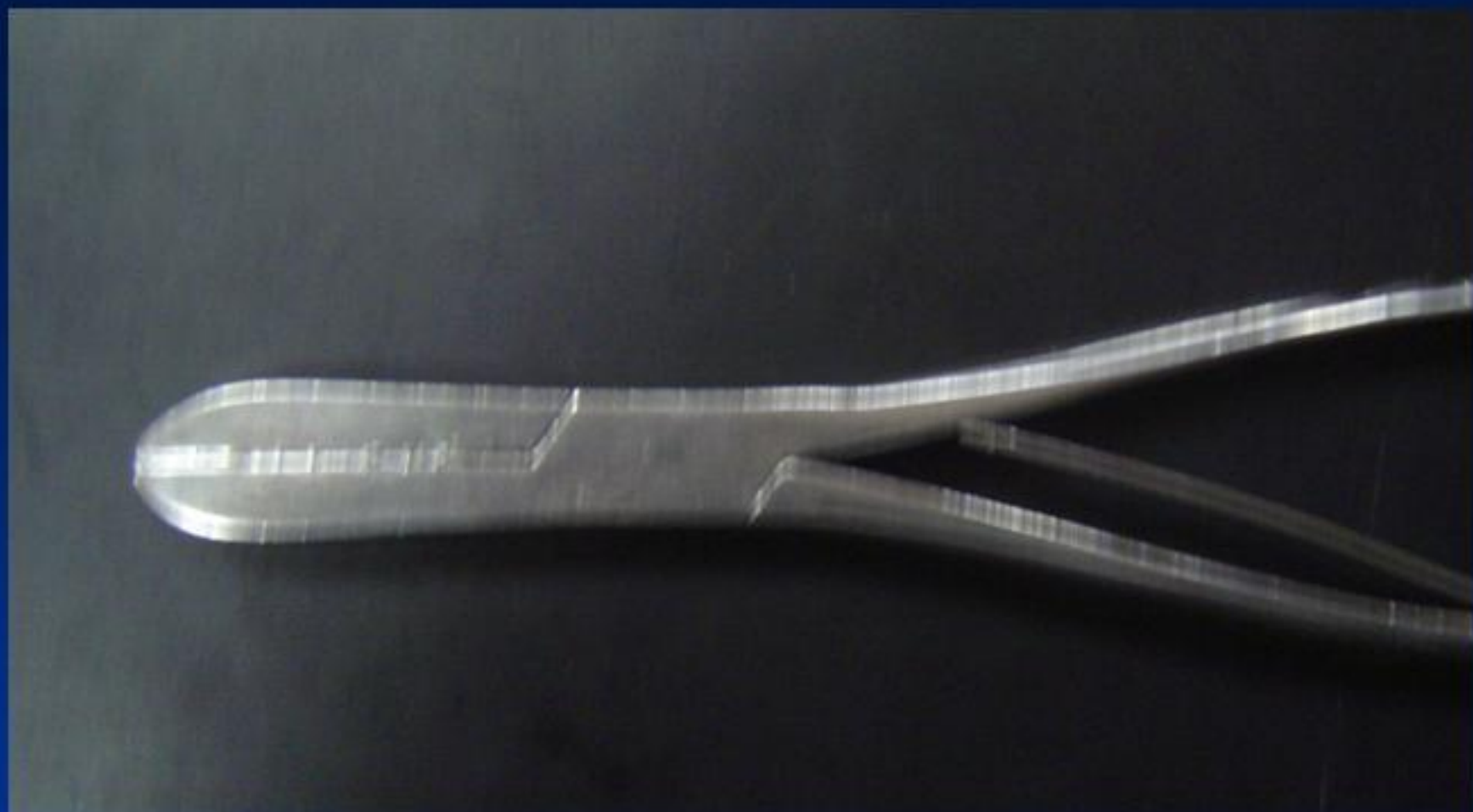

Straigh surface (Bone cutting forceps)

M. El Gindy



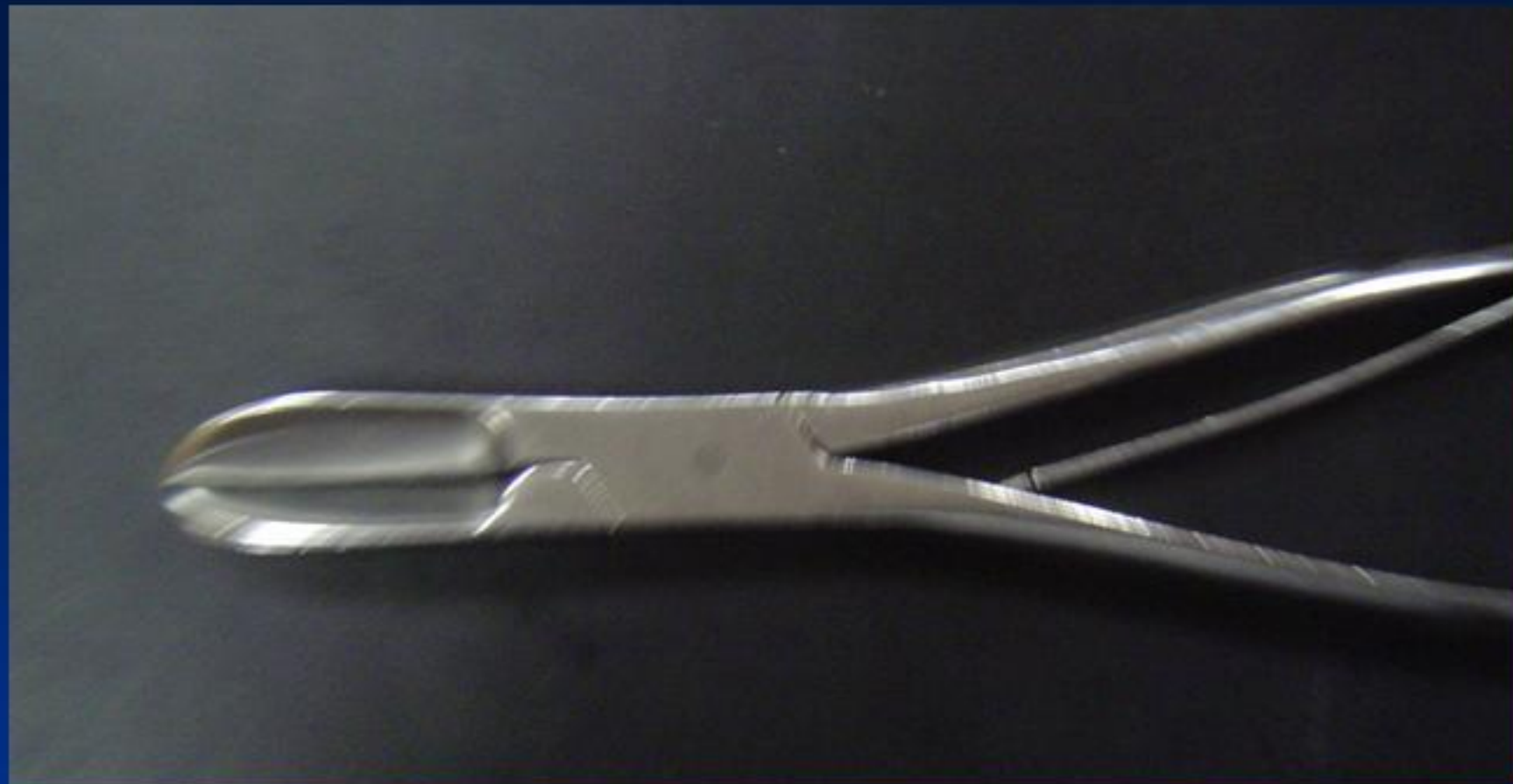

Grooved surfaca (Bone cutting forceps)

- Bone cutting
- Skull rongeur
-
- Rib shear





Circular Stapler



Linear Stapler

M. El Gindy



Linear Stapler

M. El Gindy



Urinary Stones

M. El Gindy

Enlarged spleen



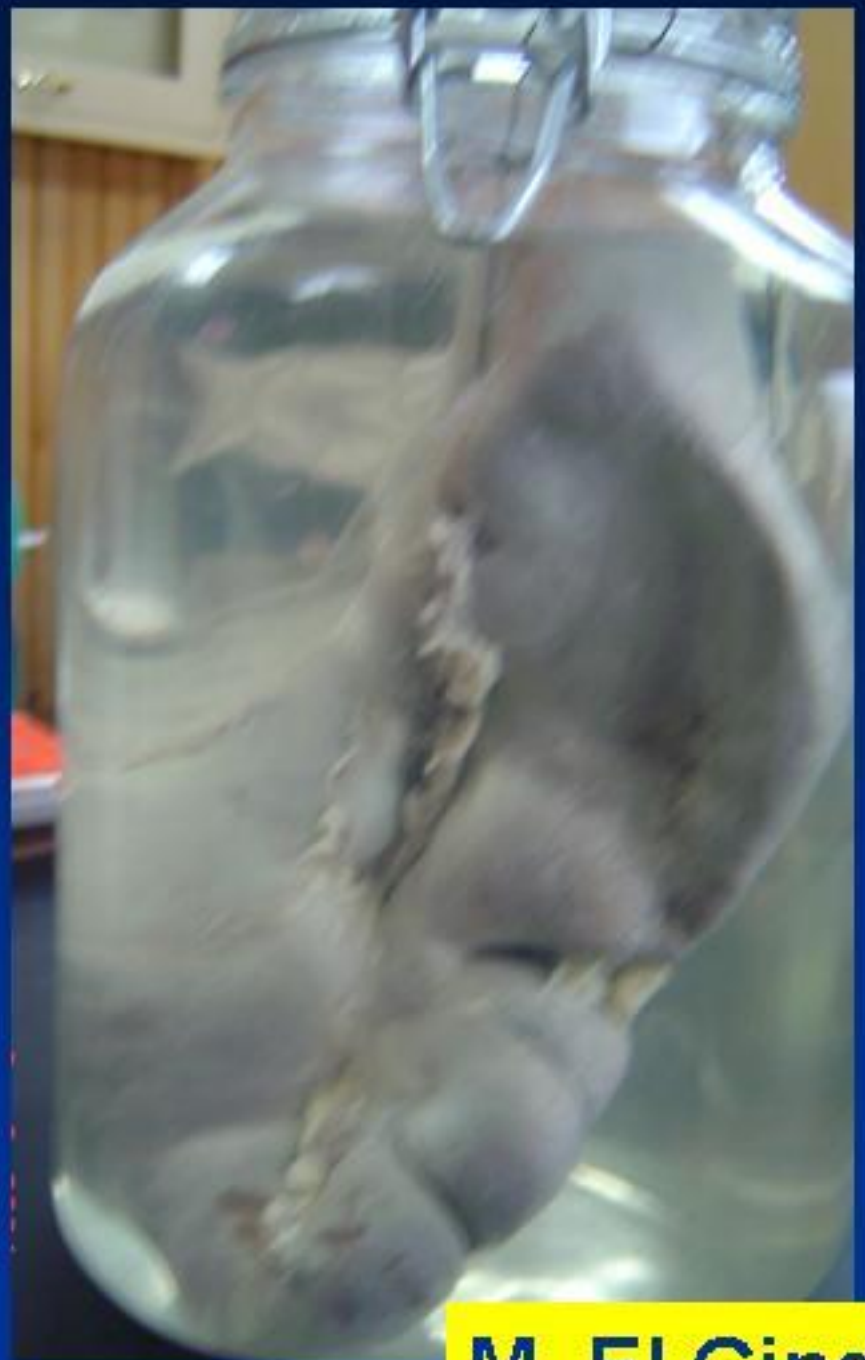

M. El Gindy

Submandibular Salivary gland with stone



M. El Gindy

Acute appendicitis



M. El Gindy

Rupture spleen



Thank You



2 6 2004

M. El Gindy